



UNIVERSIDAD NACIONAL DE CHIMBORAZO
CARRERA DE FISIOTERAPIA

Resonancia magnética

LUMBOSACRA

Rodrigo Londoño

RECuento ANATÓMICO

VISIÓN POSTERIOR



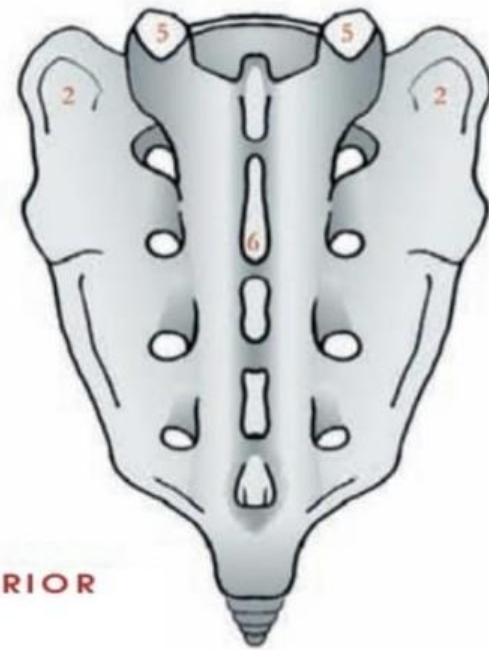

VISIÓN SUPERIOR



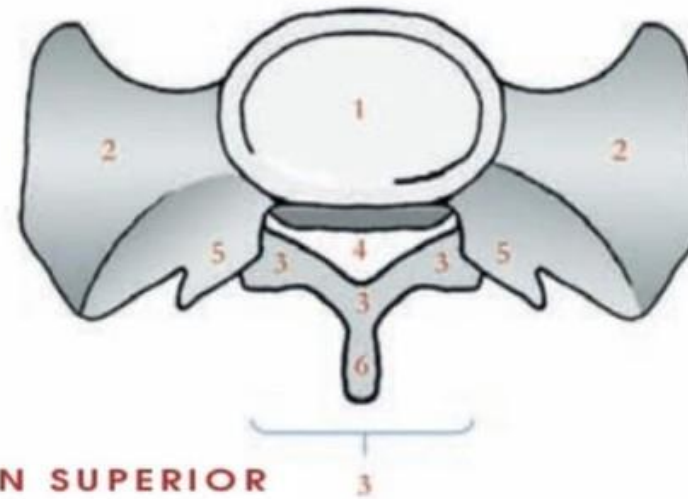

VISIÓN LATERAL



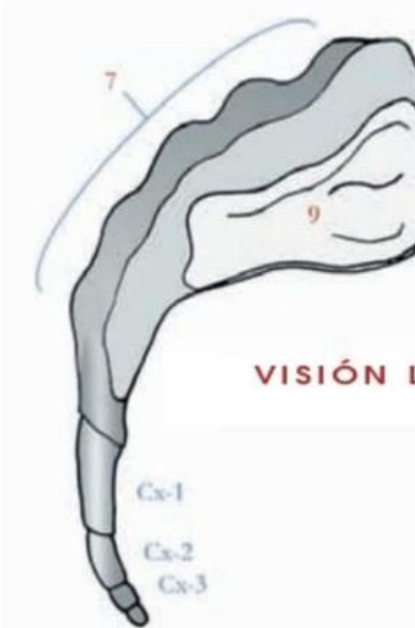

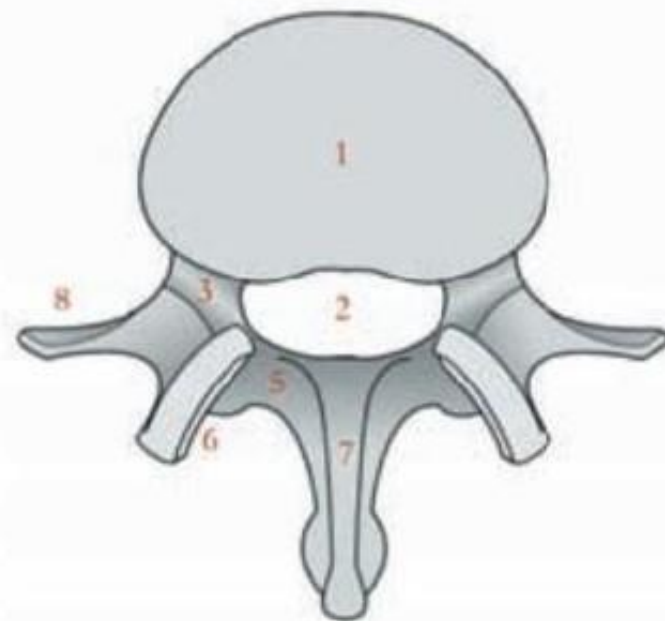

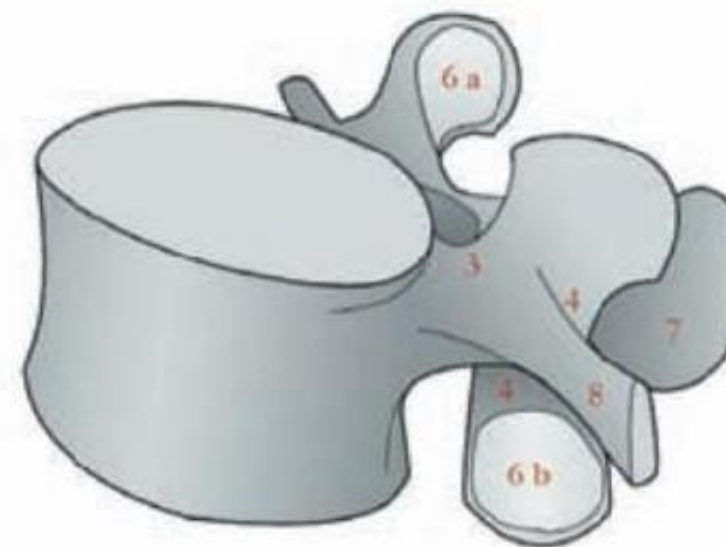

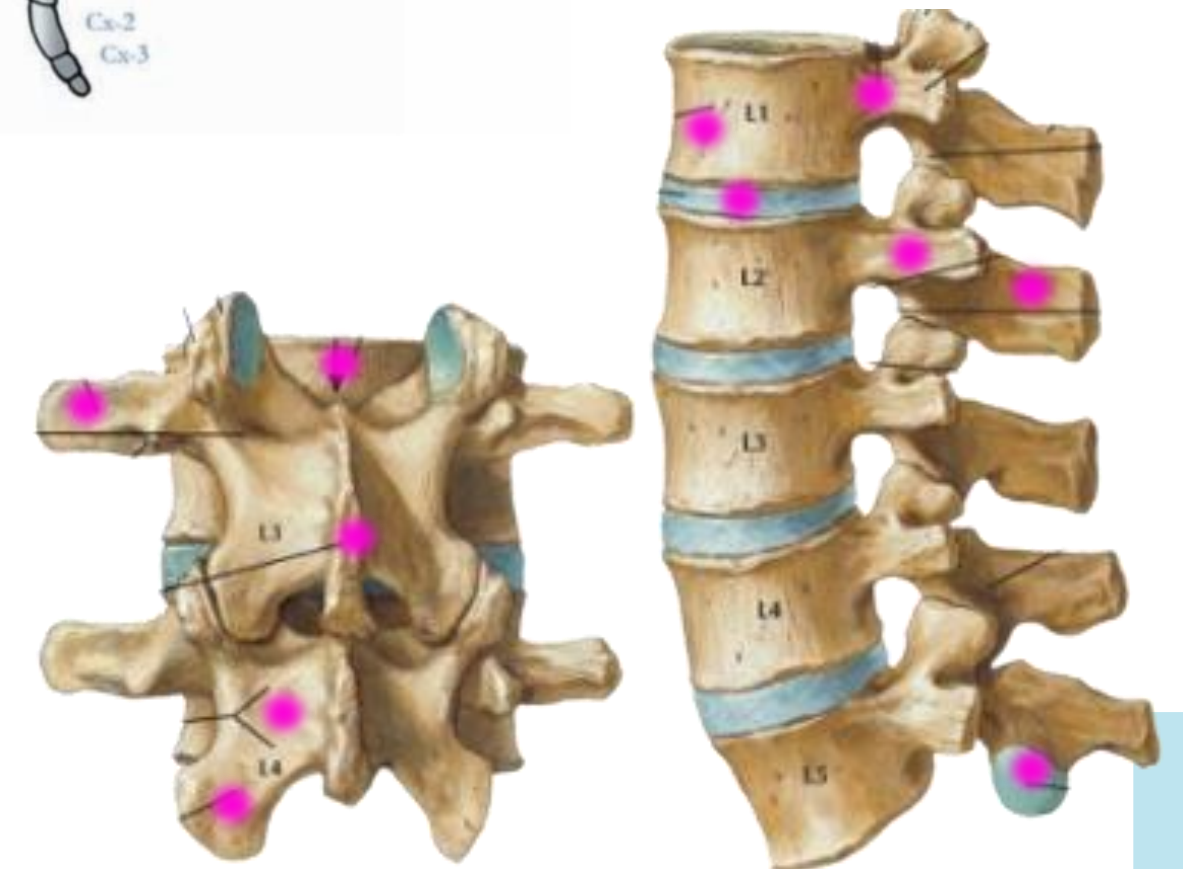

RECuento ANATÓMICO



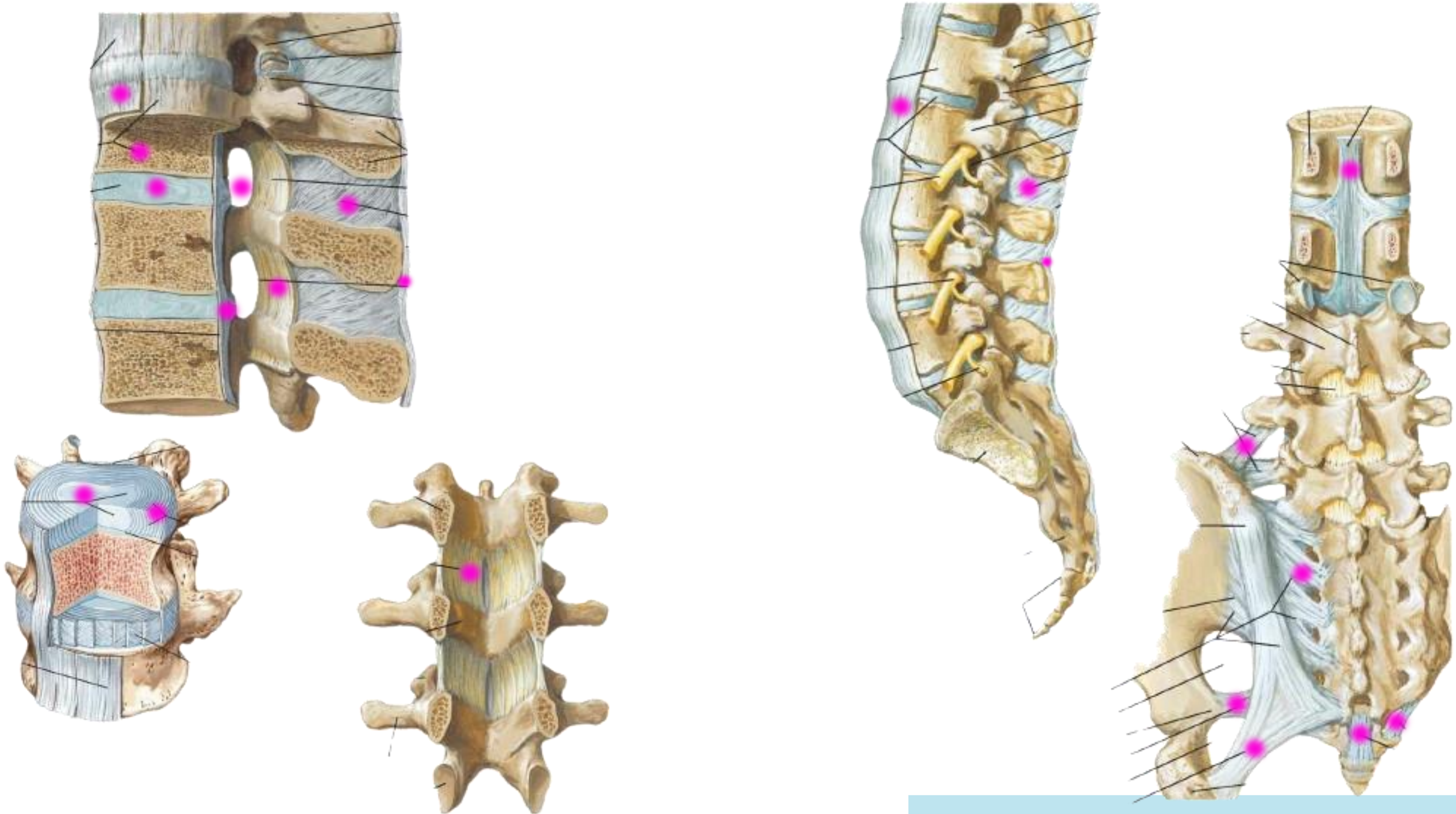

RECuento ANATÓMICO



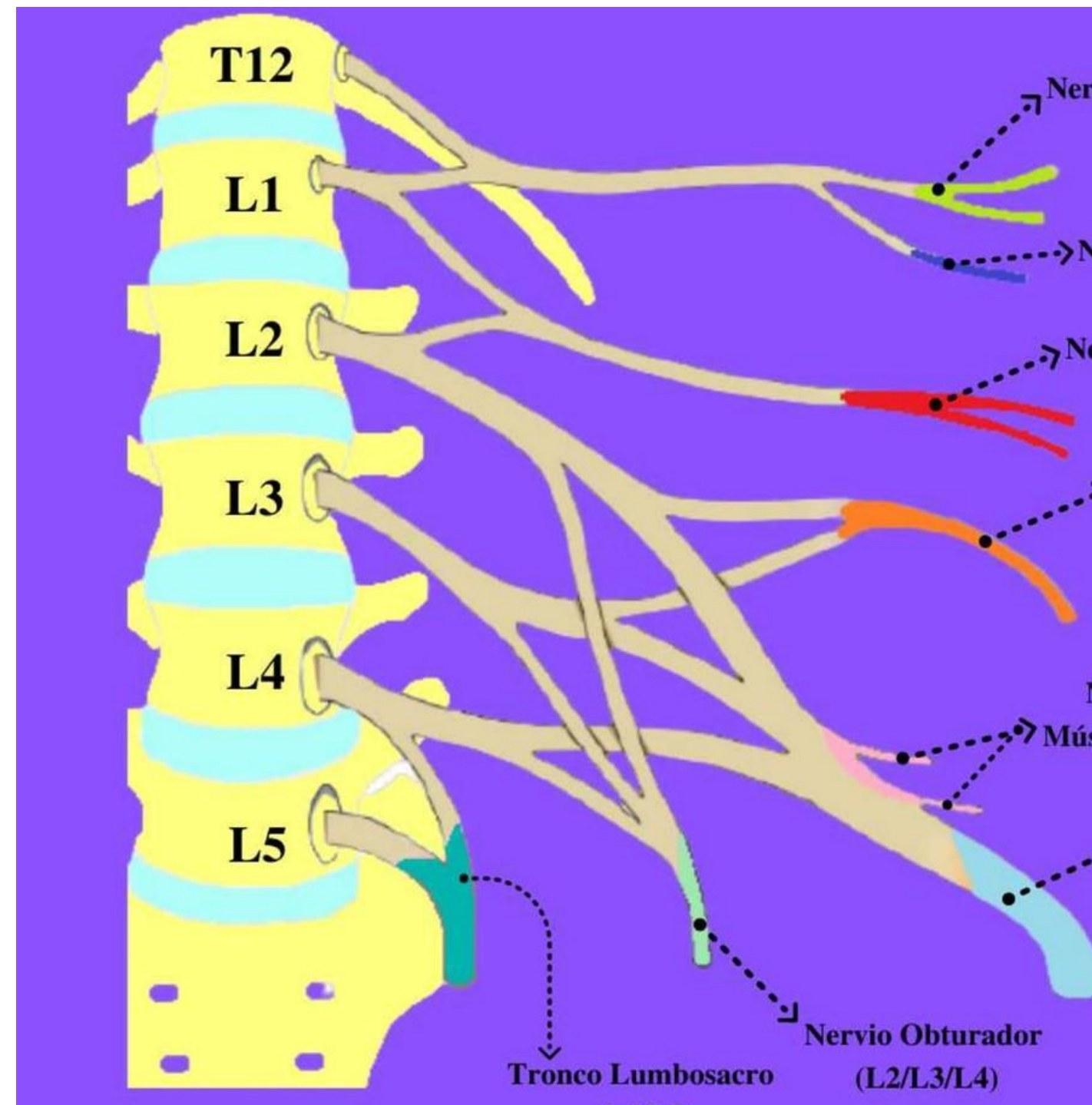

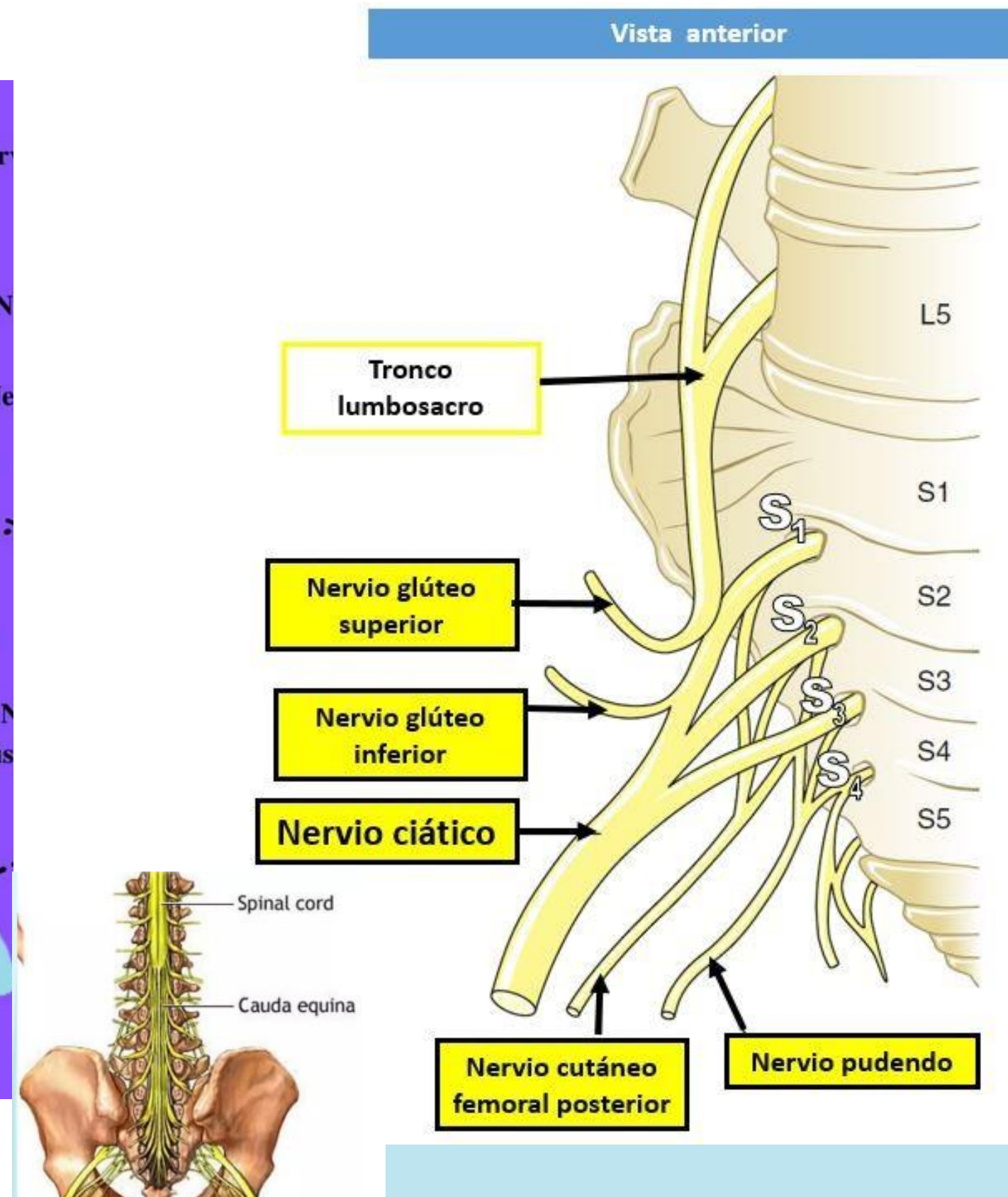

RECUEENTO ANATÓMICO



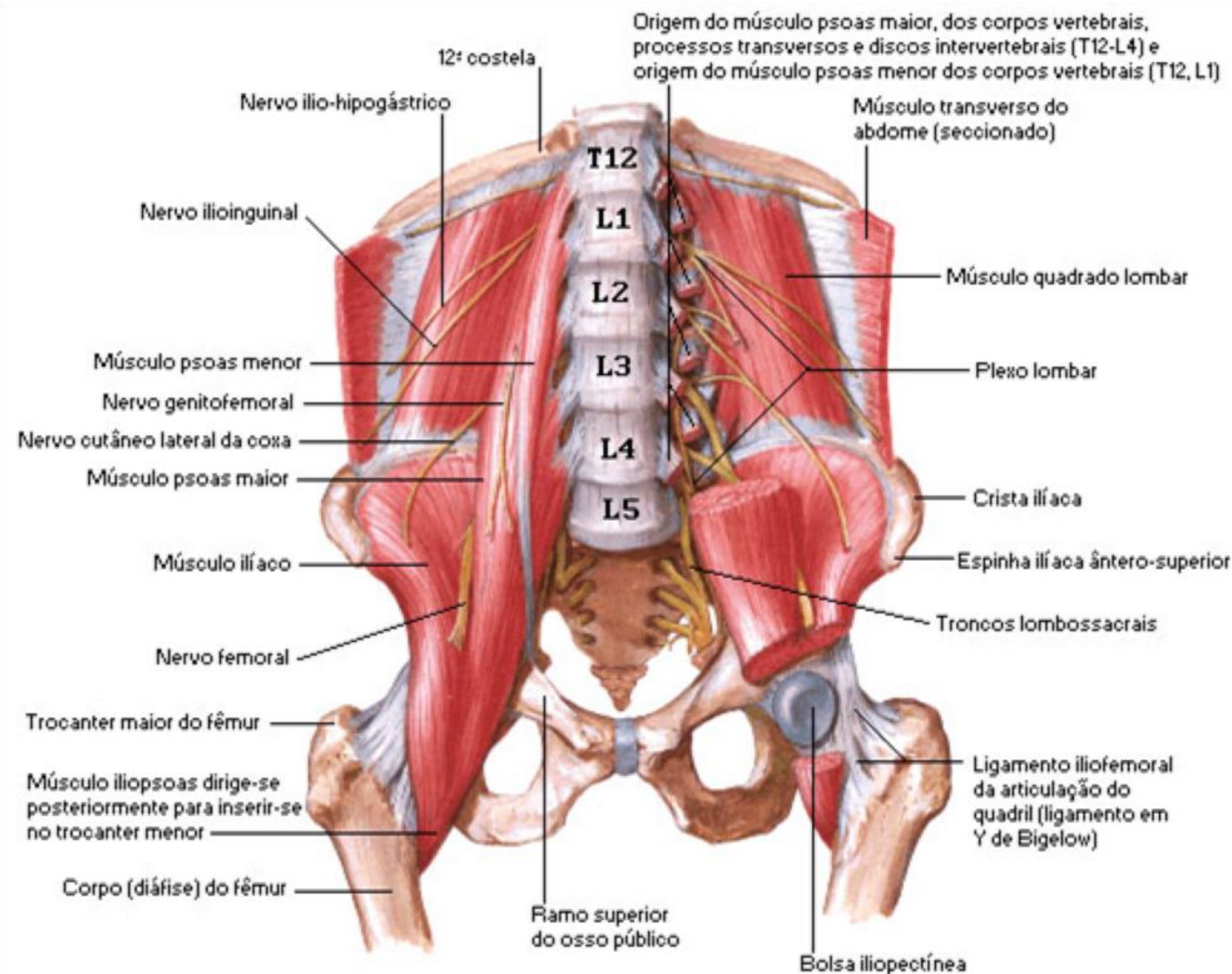

RESONANCIA MAGNETICA

Secuencia T1		
Estructura	Color	Intensidad
Agua	Negro	Hipointenso
Hueso	Blanco	Hiperintenso
Musculo	Gris medio	Isointenso
Grasa	Blanca	Hiperintenso
Ligamentos y tendones	Negro	Hipointenso
Sangre	Blanca	Hiperintenso
	Negra	Hipointenso

Secuencia T2		
Estructura	Color	Intensidad
Agua	Blanca	Hiperintenso
Hueso	Gris oscuro	Hipointenso – Isointenso
Musculo	Gris oscuro	Hipointenso – Isointenso
Grasa	Gris oscuro	Hipointenso – Isointenso
Ligamentos y tendones	Negro	Hipointenso
Sangre	Blanca	Hiperintenso
	Negra	Hipointenso

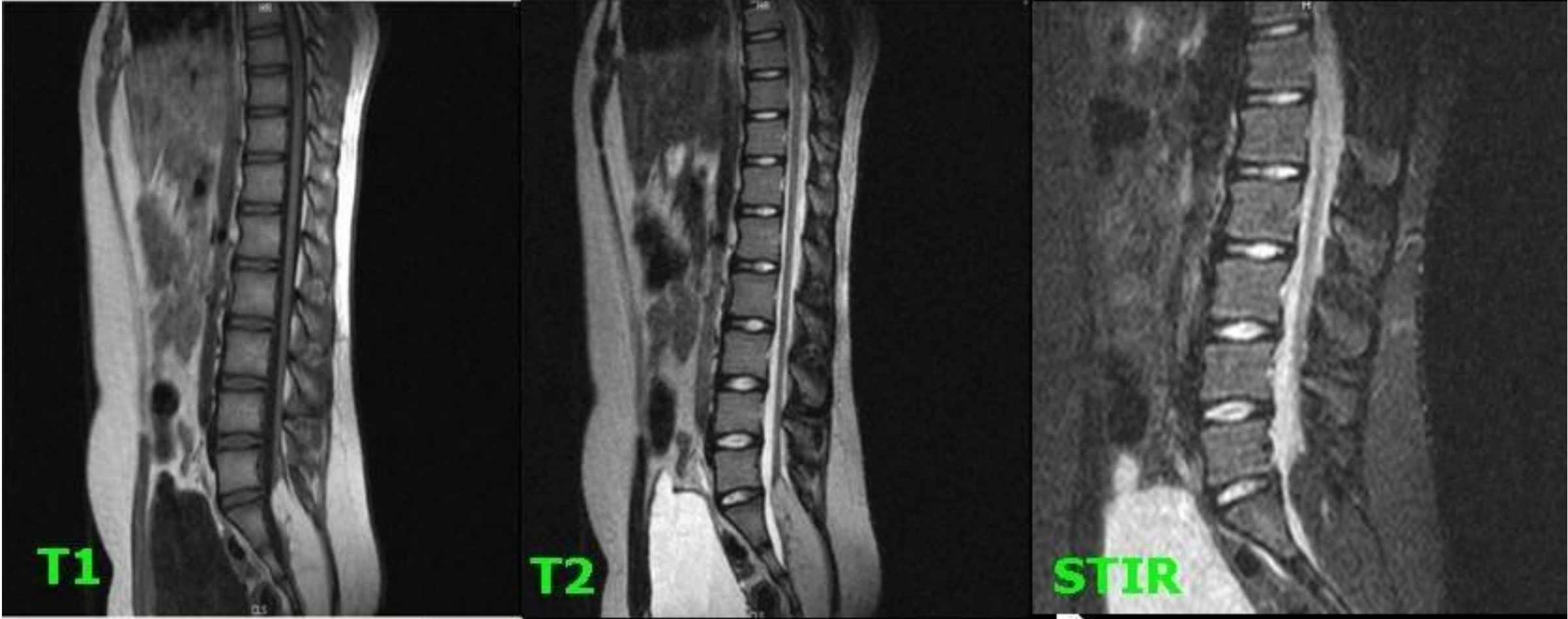

a



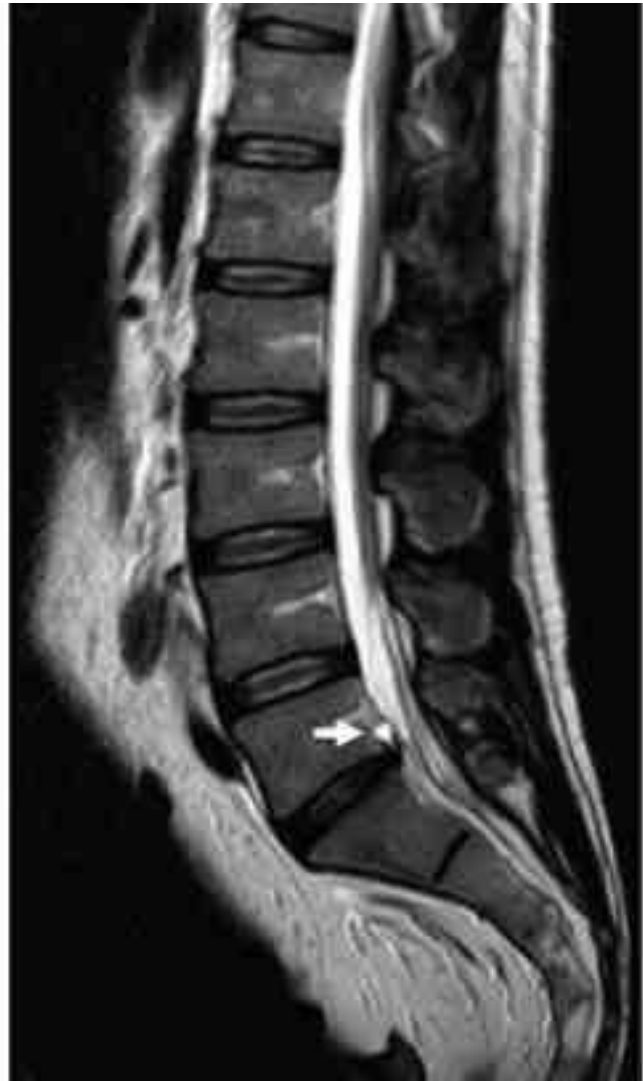

b

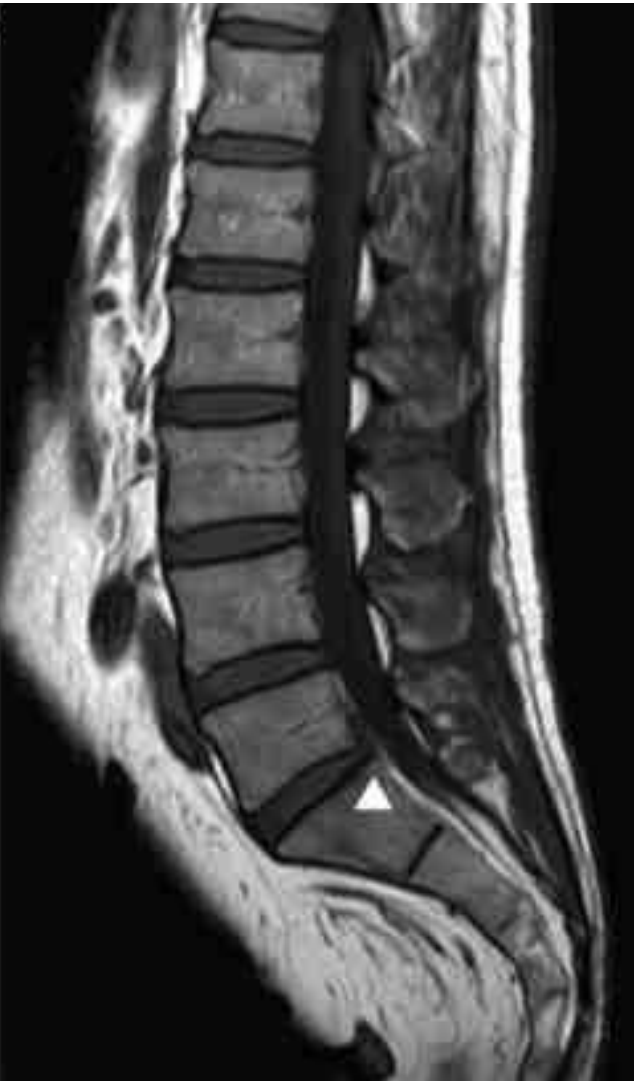

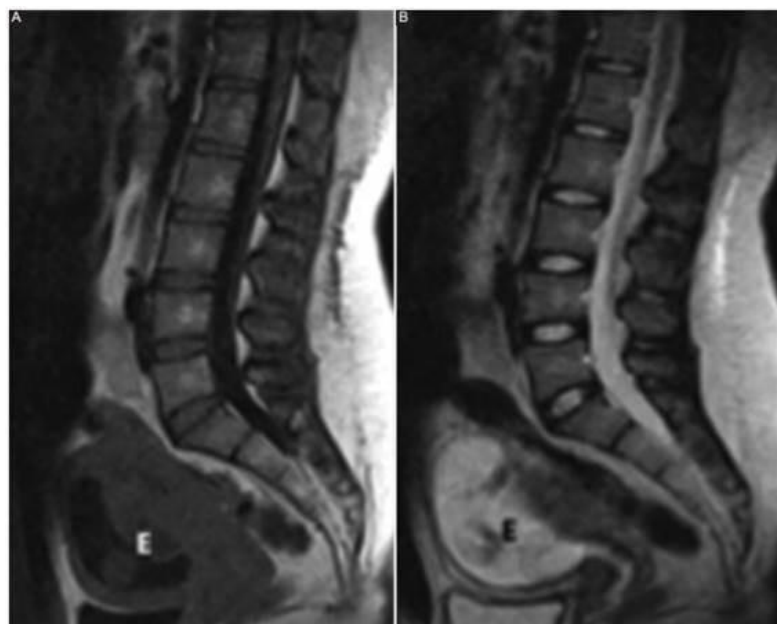

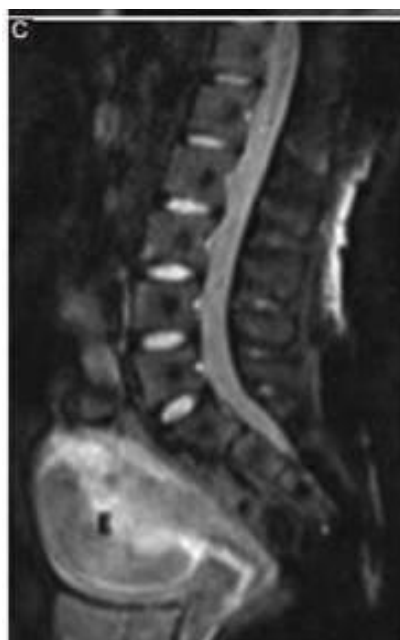

(A) SECUENCIA T1 PLANO SAFIITAL, (B) SECUENCIA T2 PLANO SAFIITAL, (C) SECUENCIA STIR PLANO SAFIITAL

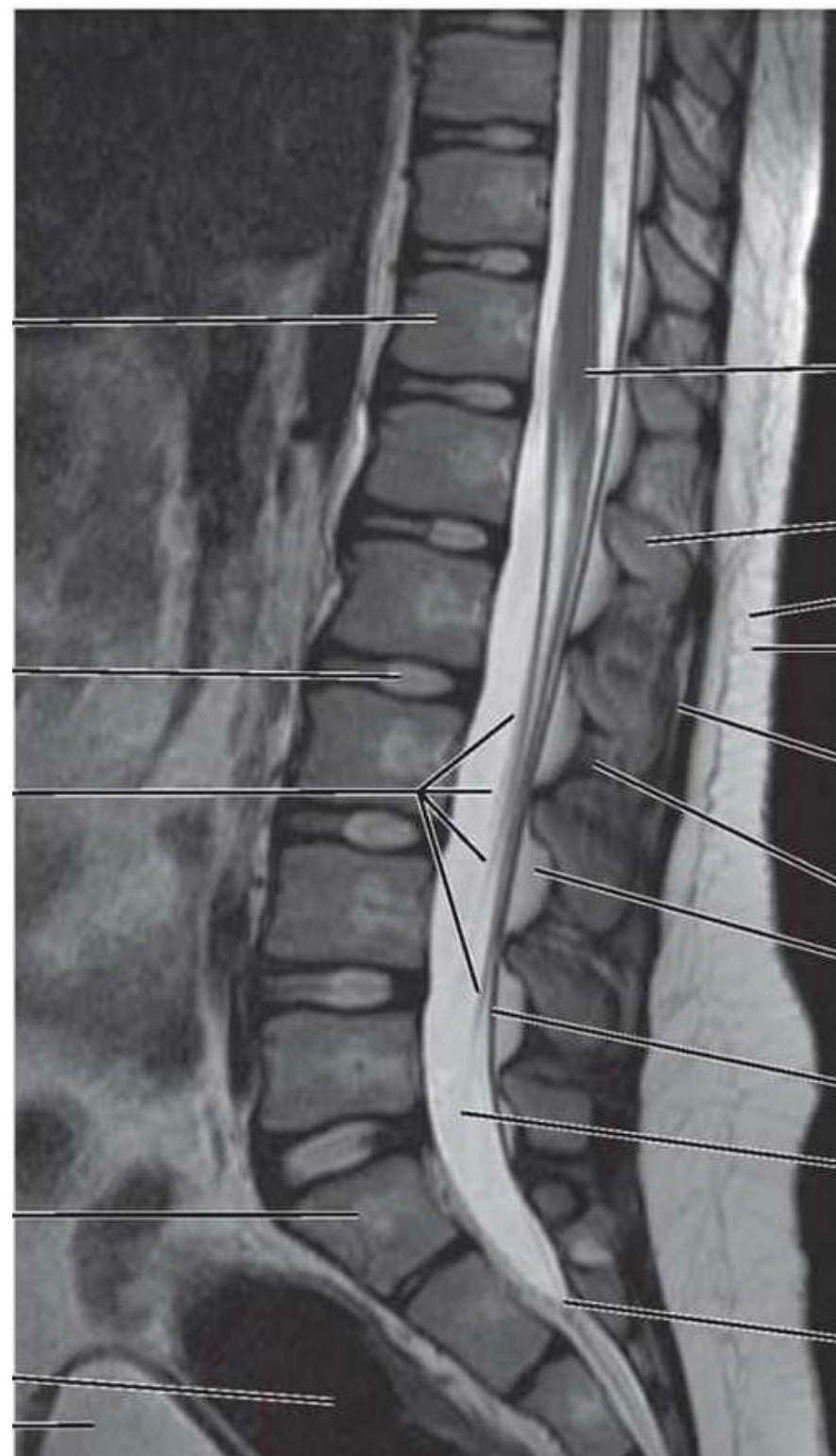

SAFIITAL T2

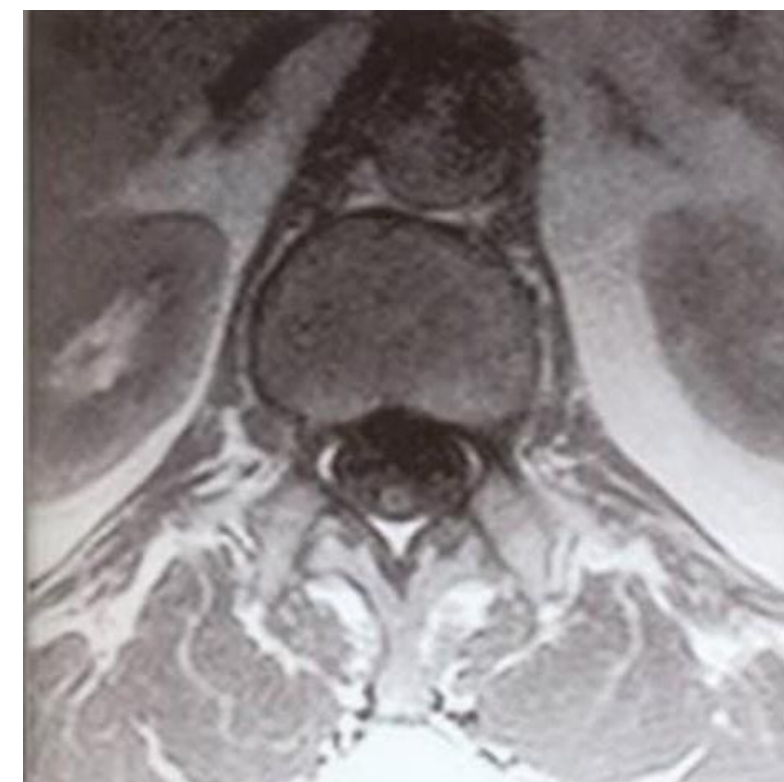

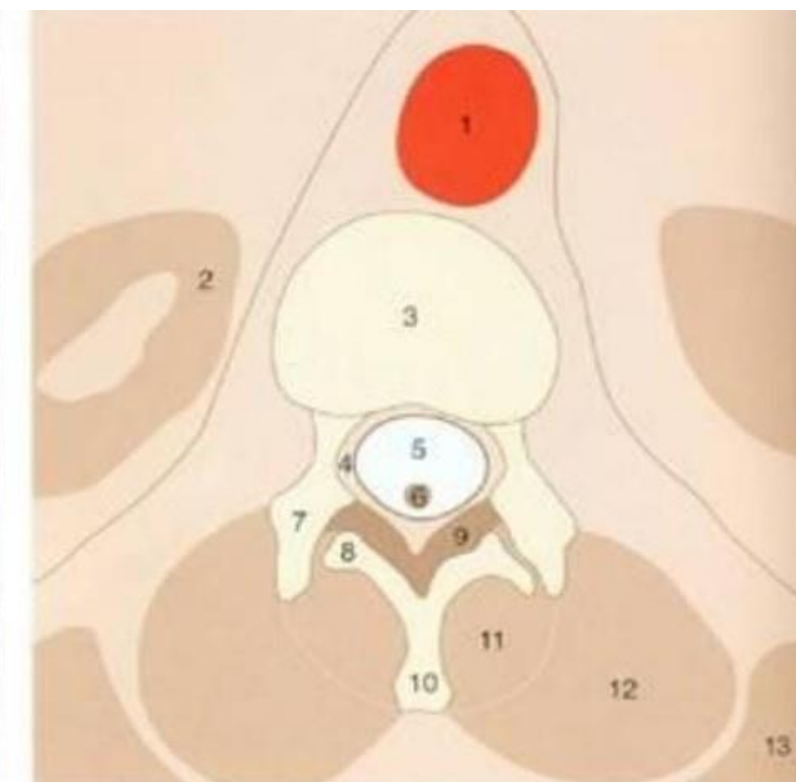

AXIAL T1





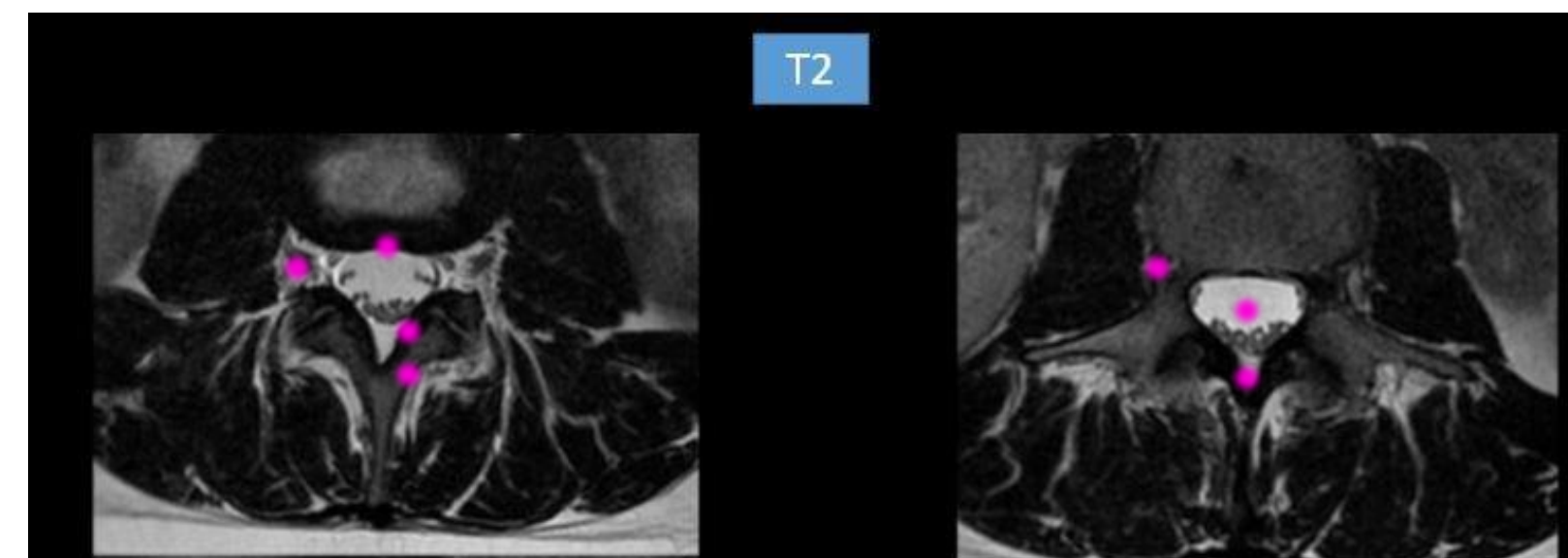

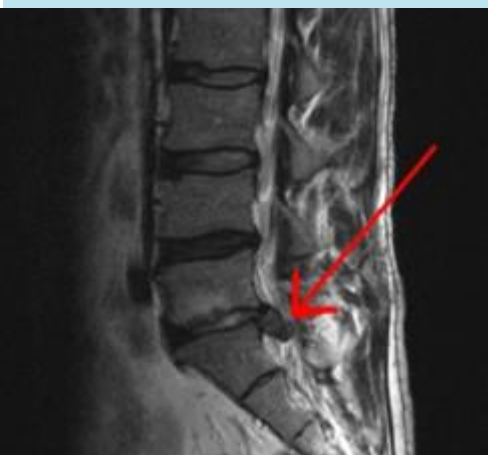

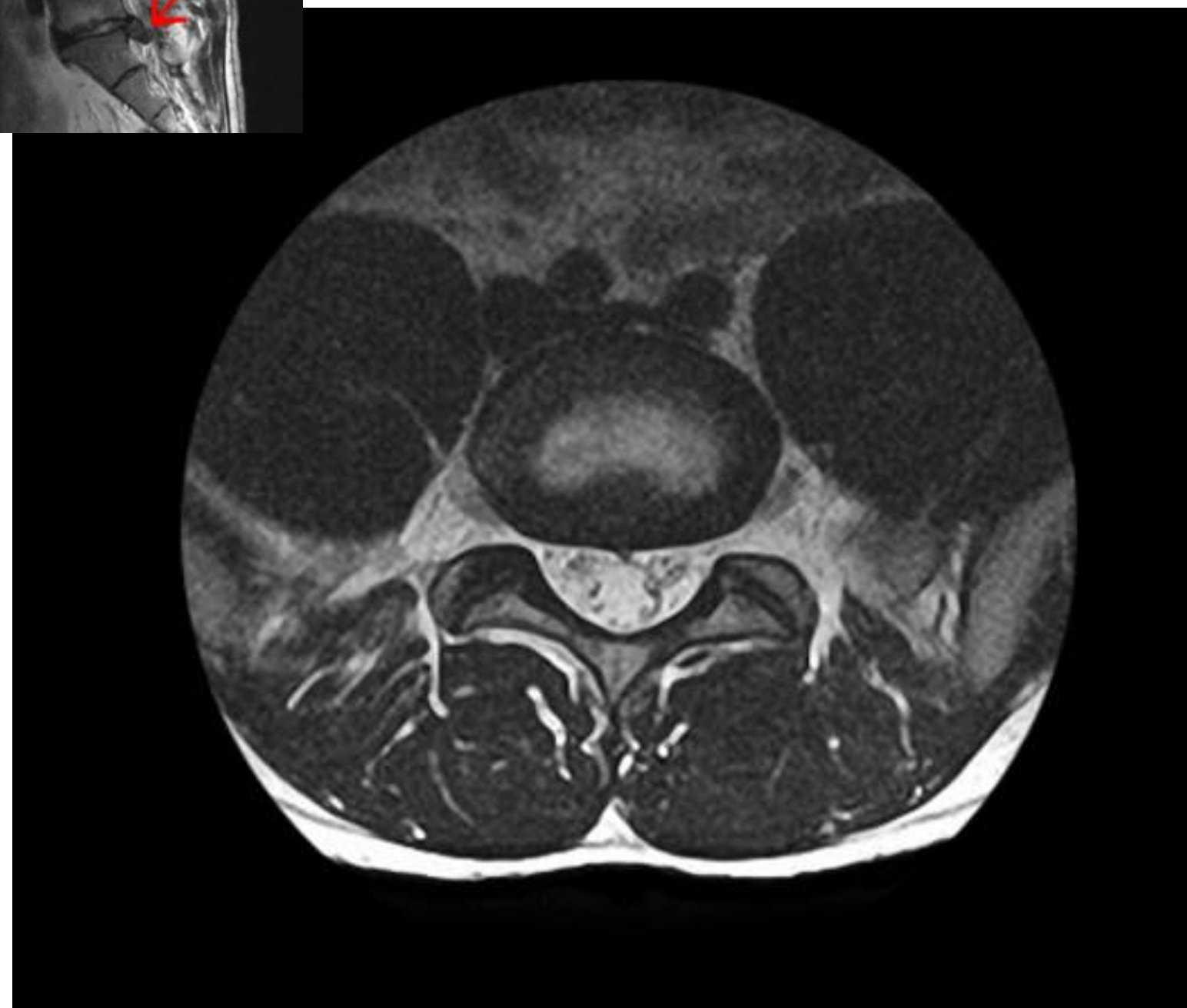

T2 AXIAL



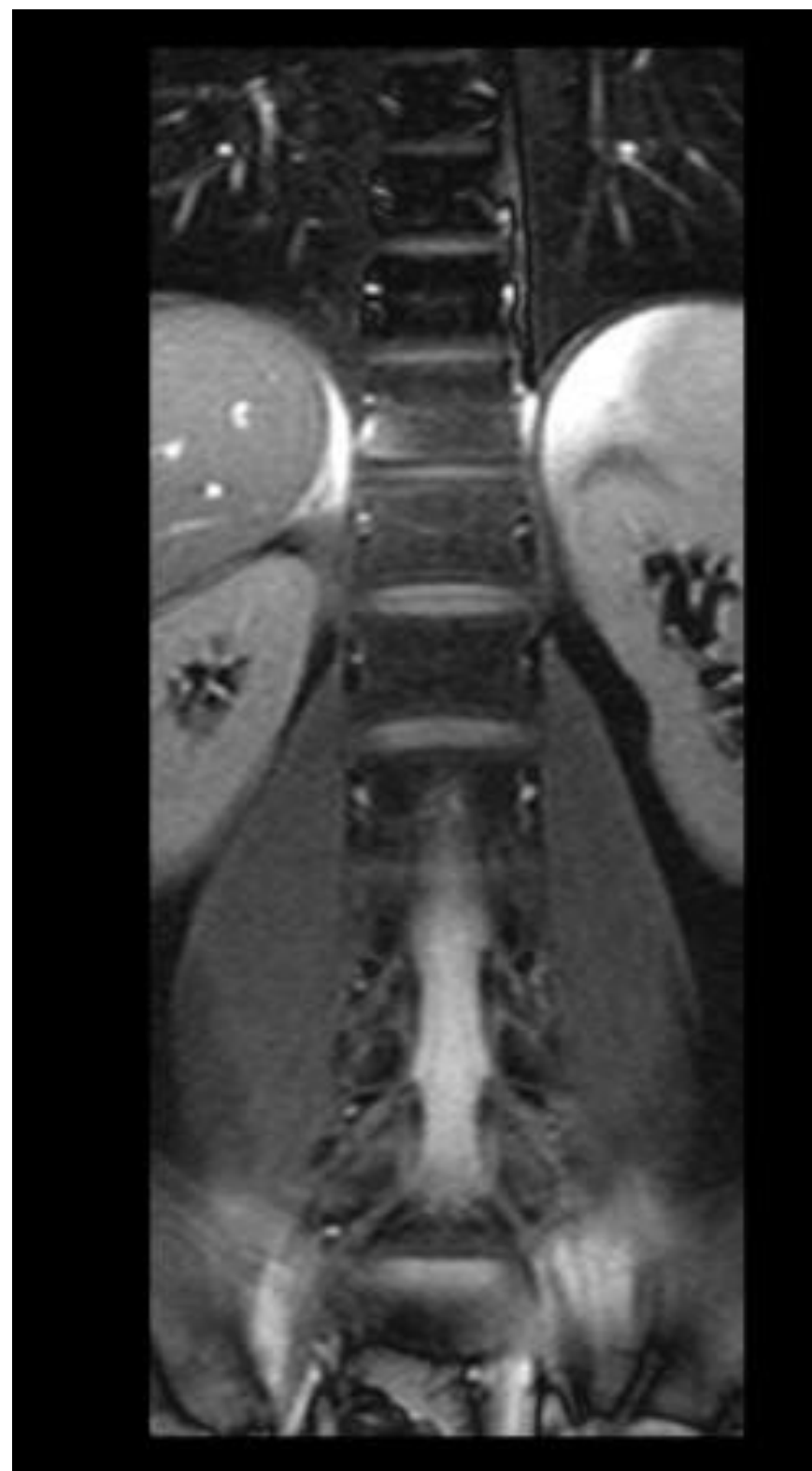

T2 CORONAL



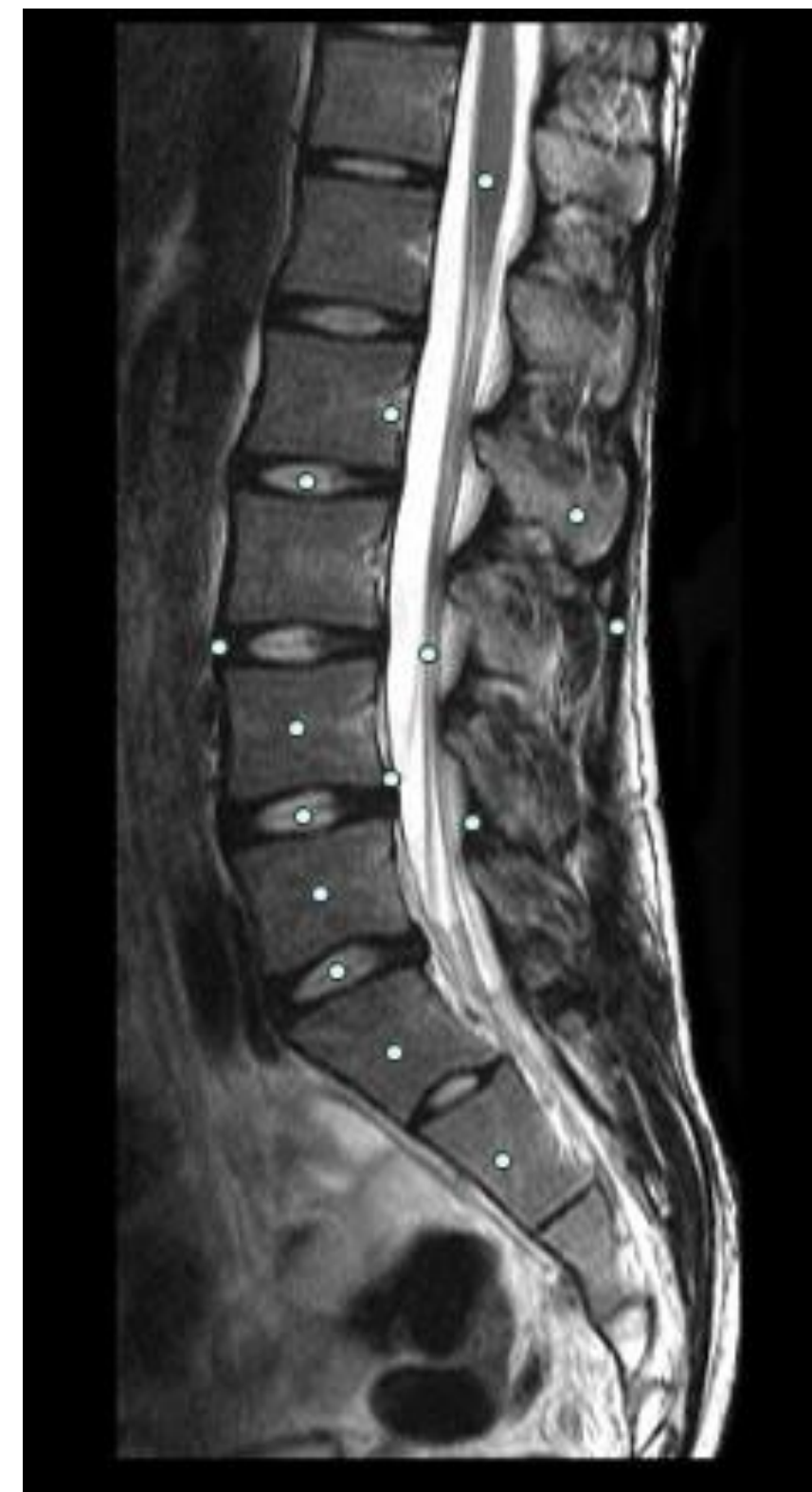

T2 SAGITTAL

BIBLIOGRAFIA

- **MOORE, K. L., DALLEY, A. F., & AFIUR, A. M. R. (2017). CLINICALLY ORIENTED ANATOMY. 8ª EDICIÓN. WOLTERS KLUWER.**
- **EDELMAN, R. R., HESSELINK, J. R., & ZLATKIN, M. B. (2013). CLINICAL MAGNETIC RESONANCE IMAGING. 4ª EDICIÓN. ELSEVIER.**
- **TUBBS, R. S., RIZK, E., SHOJA, M. M., LOUKAS, M., BARBARO, N., & SPINNER, R. J. (2015). NERVE AND NERVE INJURIES: VOL 1: HISTORY, EMBRYOLOGY, ANATOMY, IMAGING, AND DIAGNOSTICS. ELSEVIER.**



fiRACIAS