

Morfofisiología

Universidad Nacional de Chimborazo

Salud C

Músculos de la Cabeza y Cuello

Grupo 1

Juliana López

Cinthia Galeas

Pamela Pilataxi

Marcia Guamán

Silvana Paca



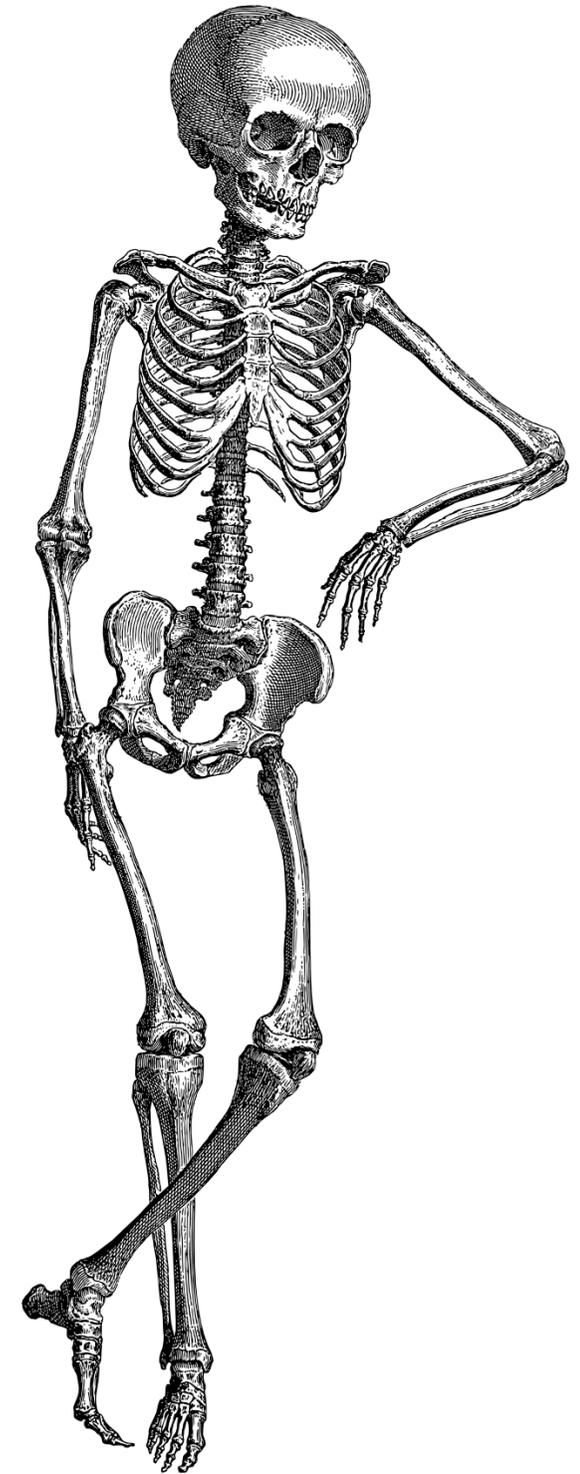

MÚSCULOS DE LA CABEZA



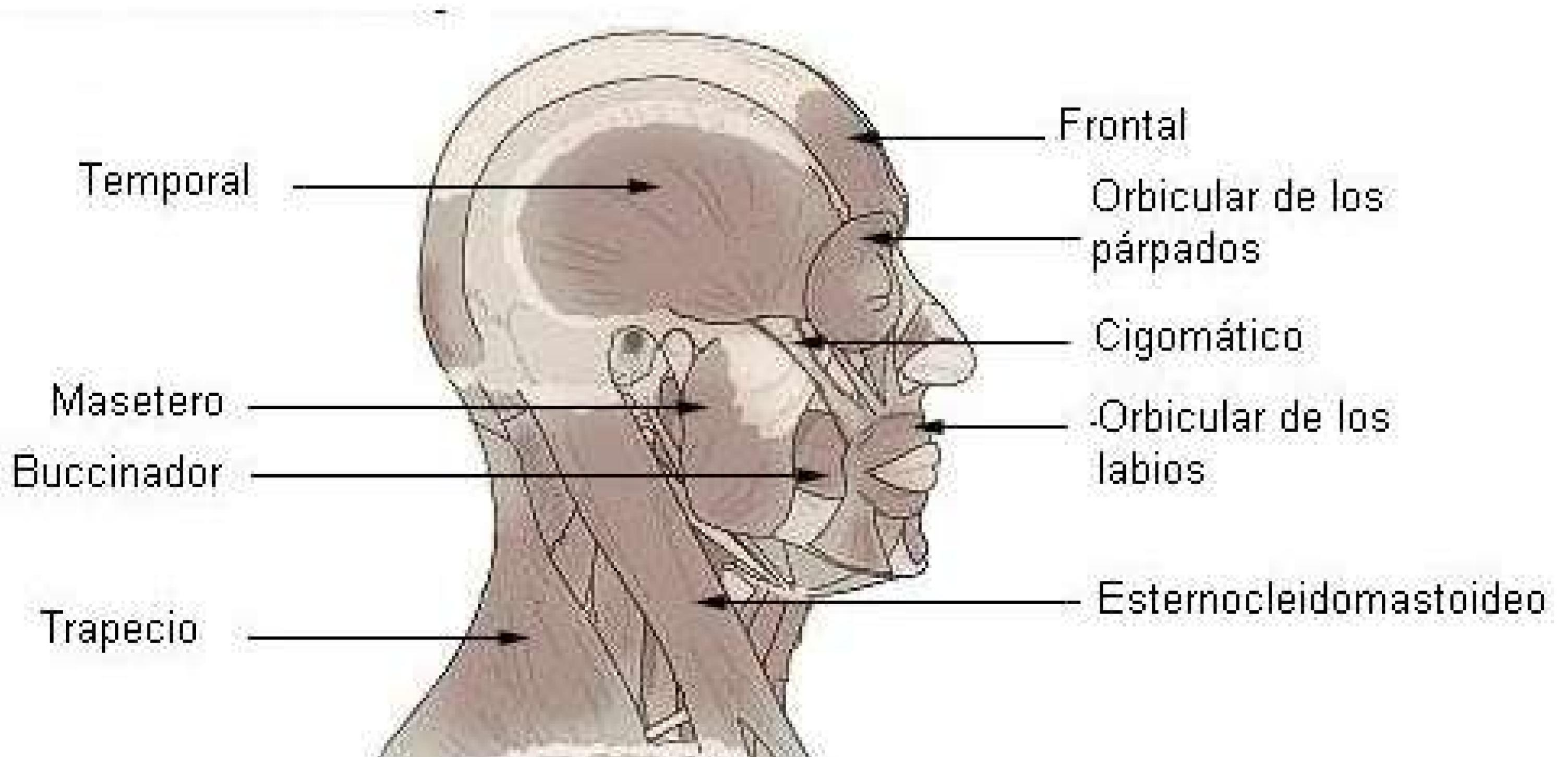

Músculo Temporal

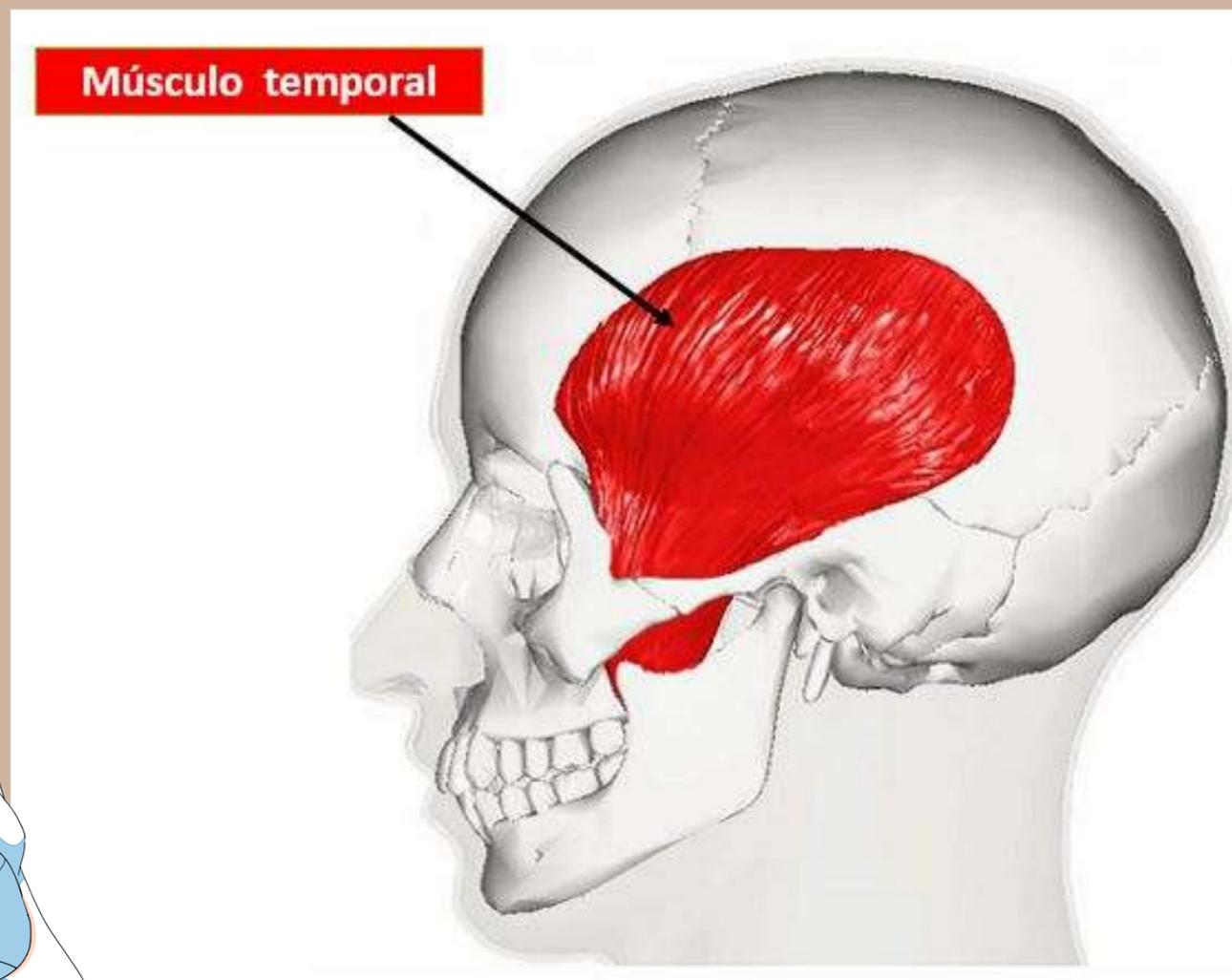

Músculo Masetero

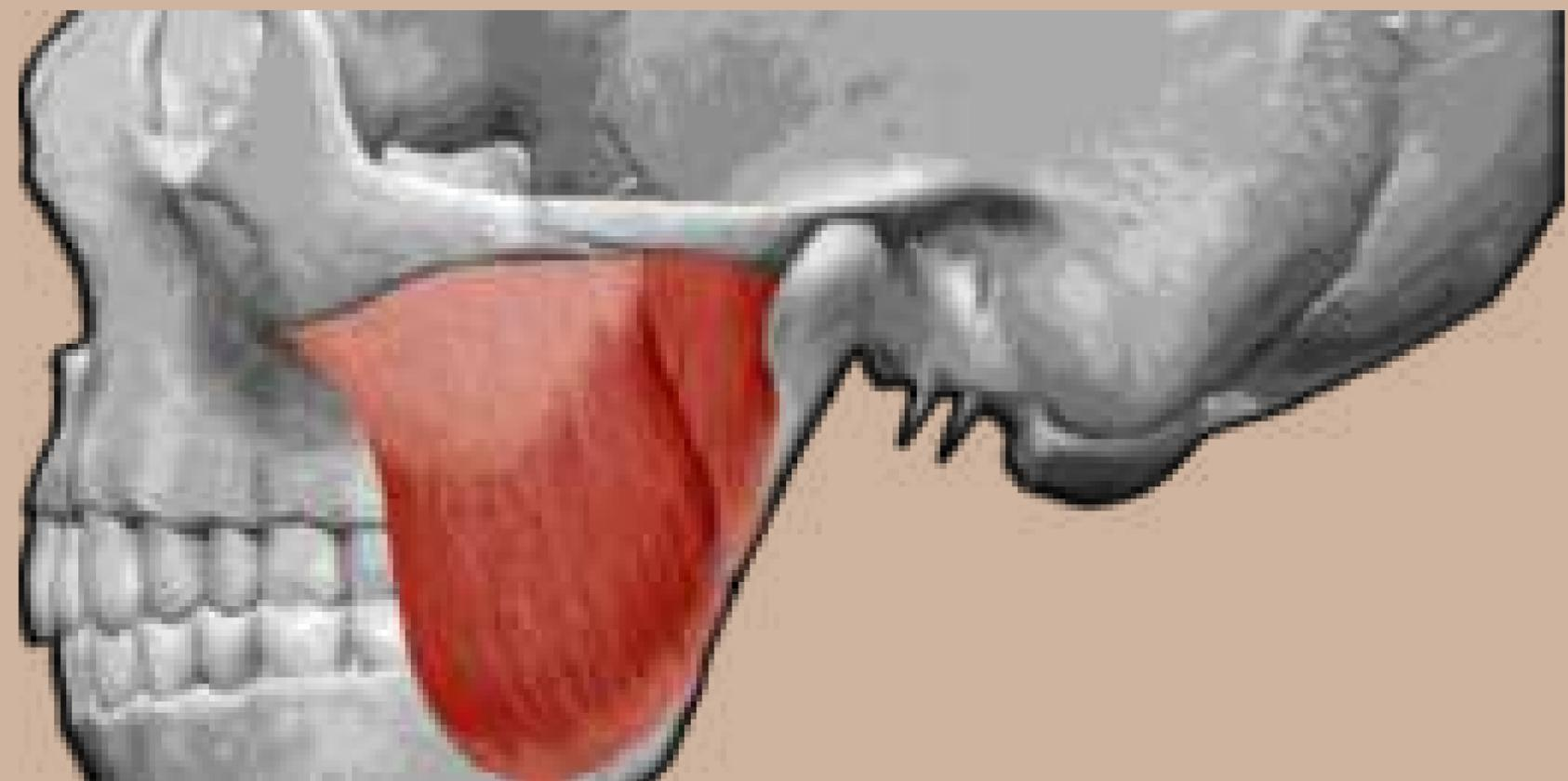

Músculo Pterigoideal

Músculo Frontal

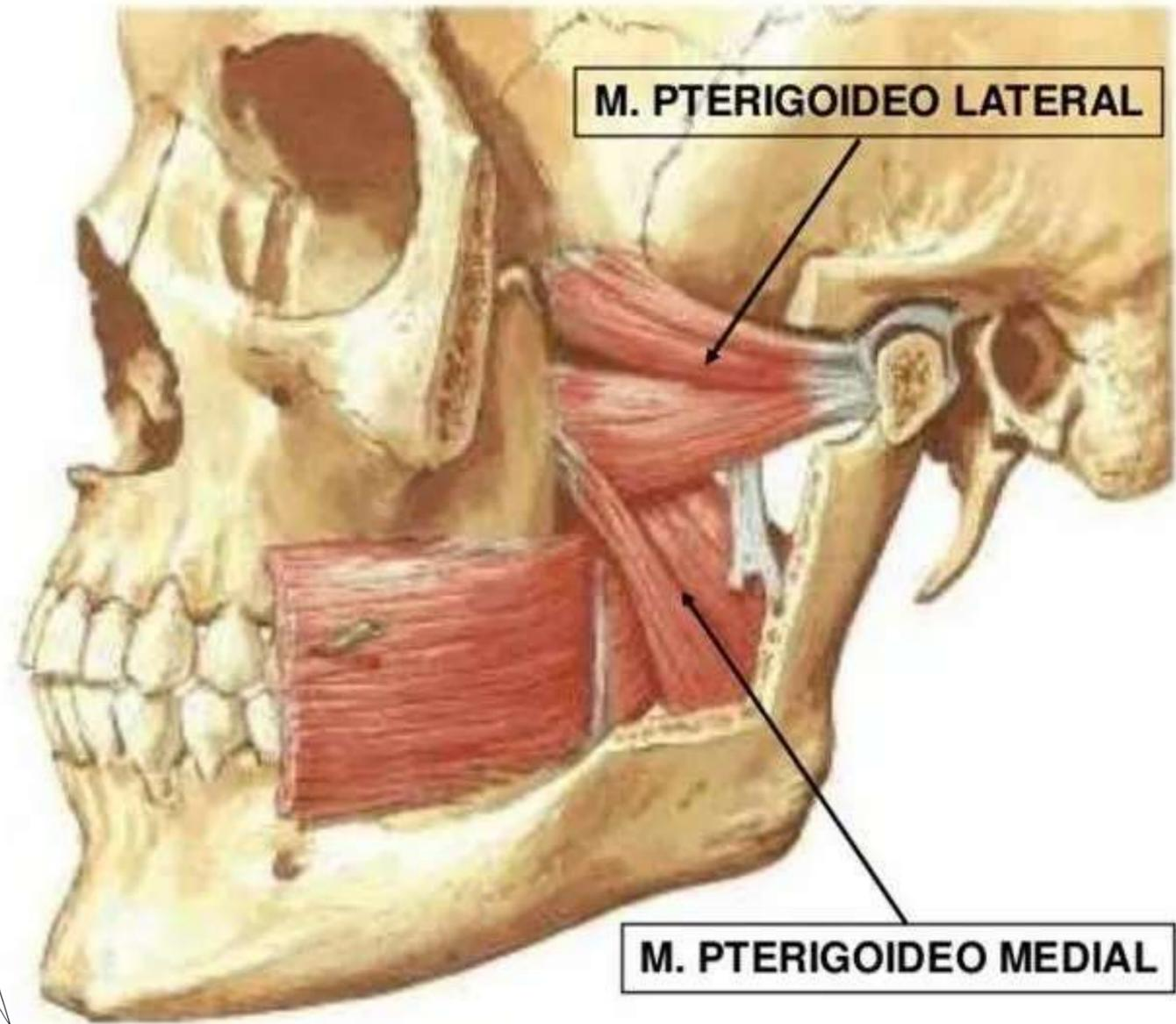

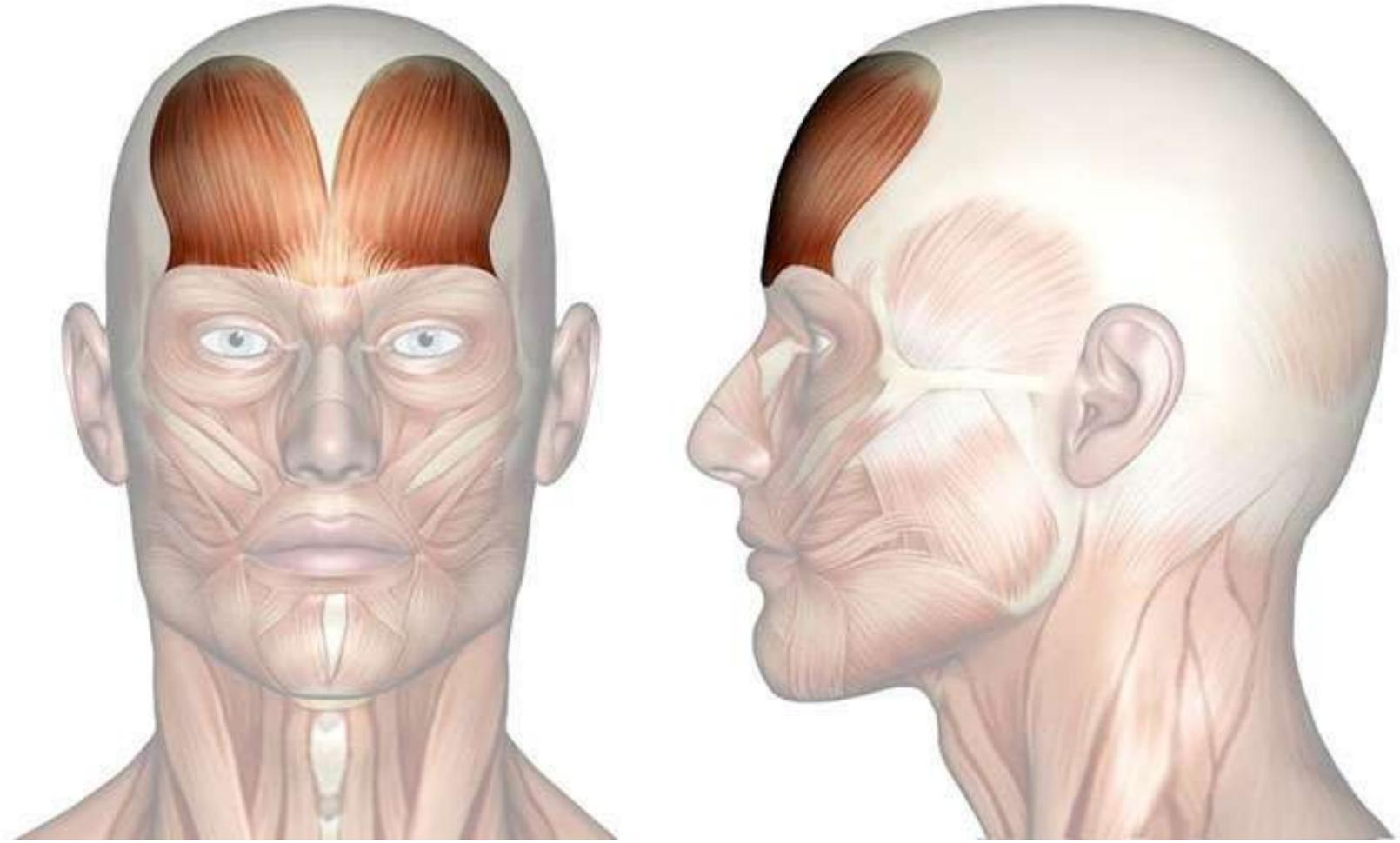

Músculo Digástrico



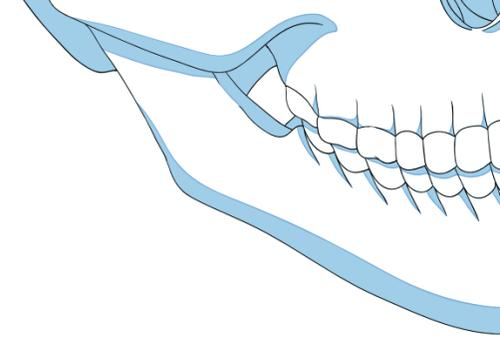

Vista anterior del cuello

Vista lateral del cuello



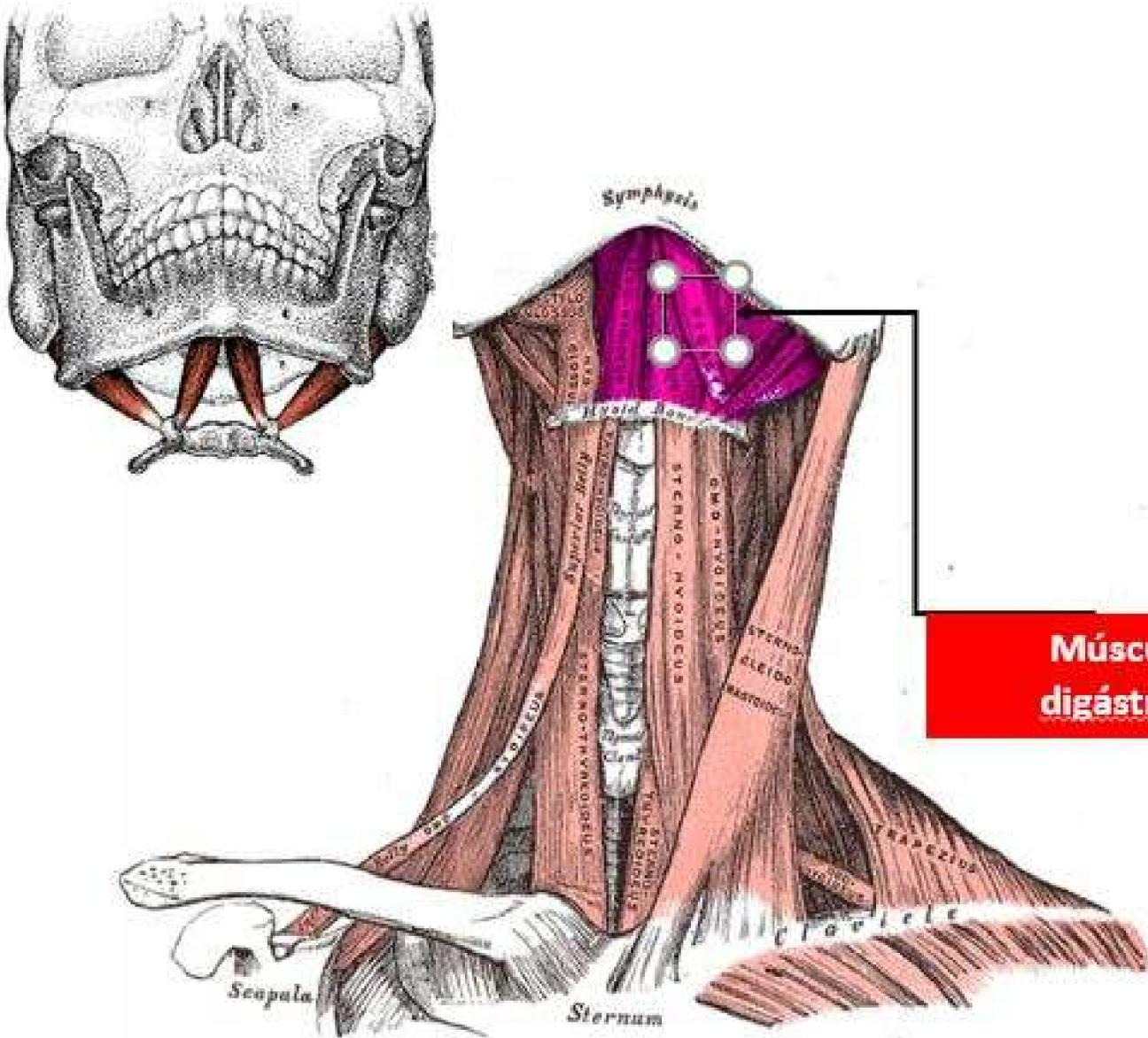

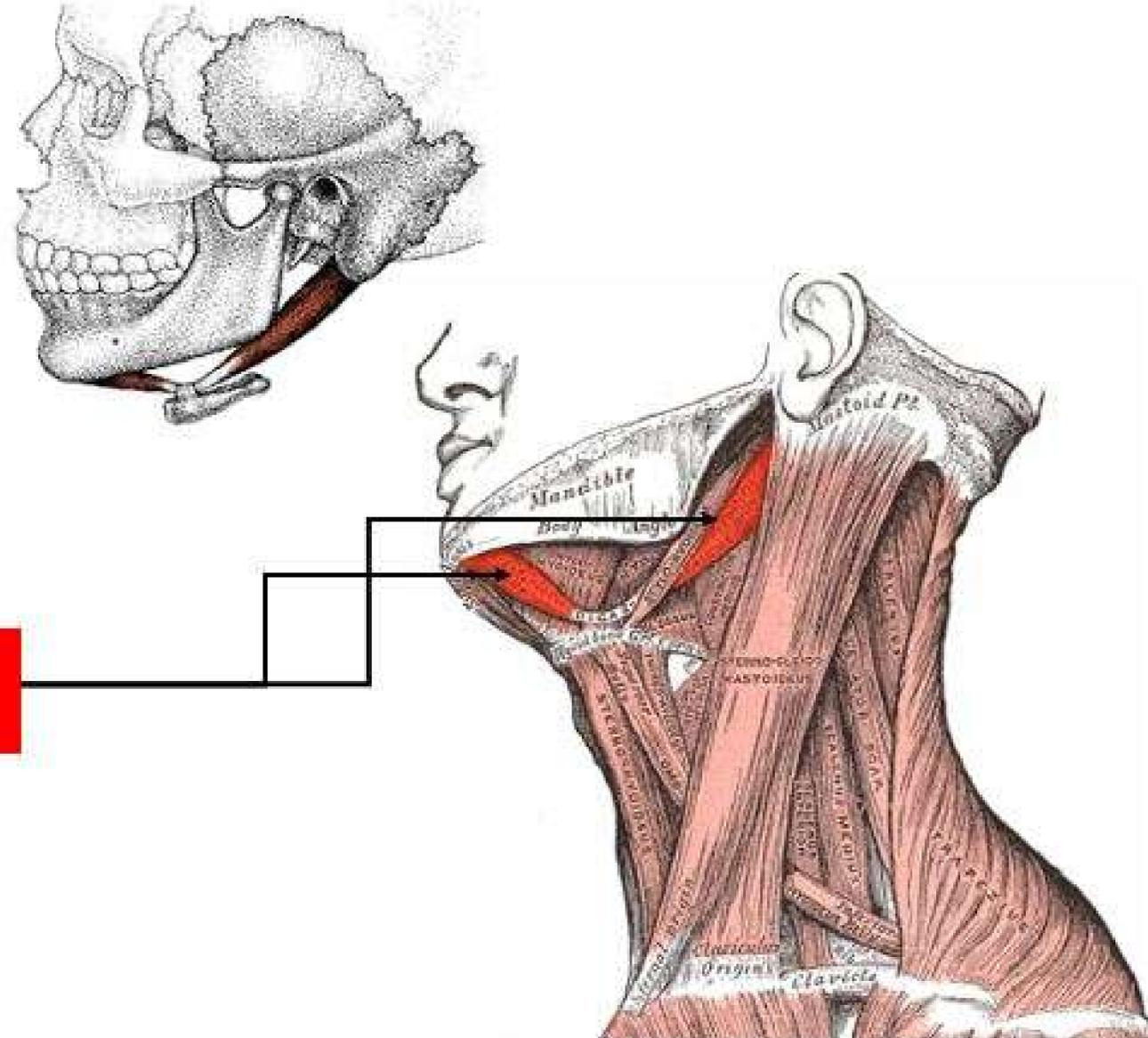

Músculo digástrico

Músculos del Cuello



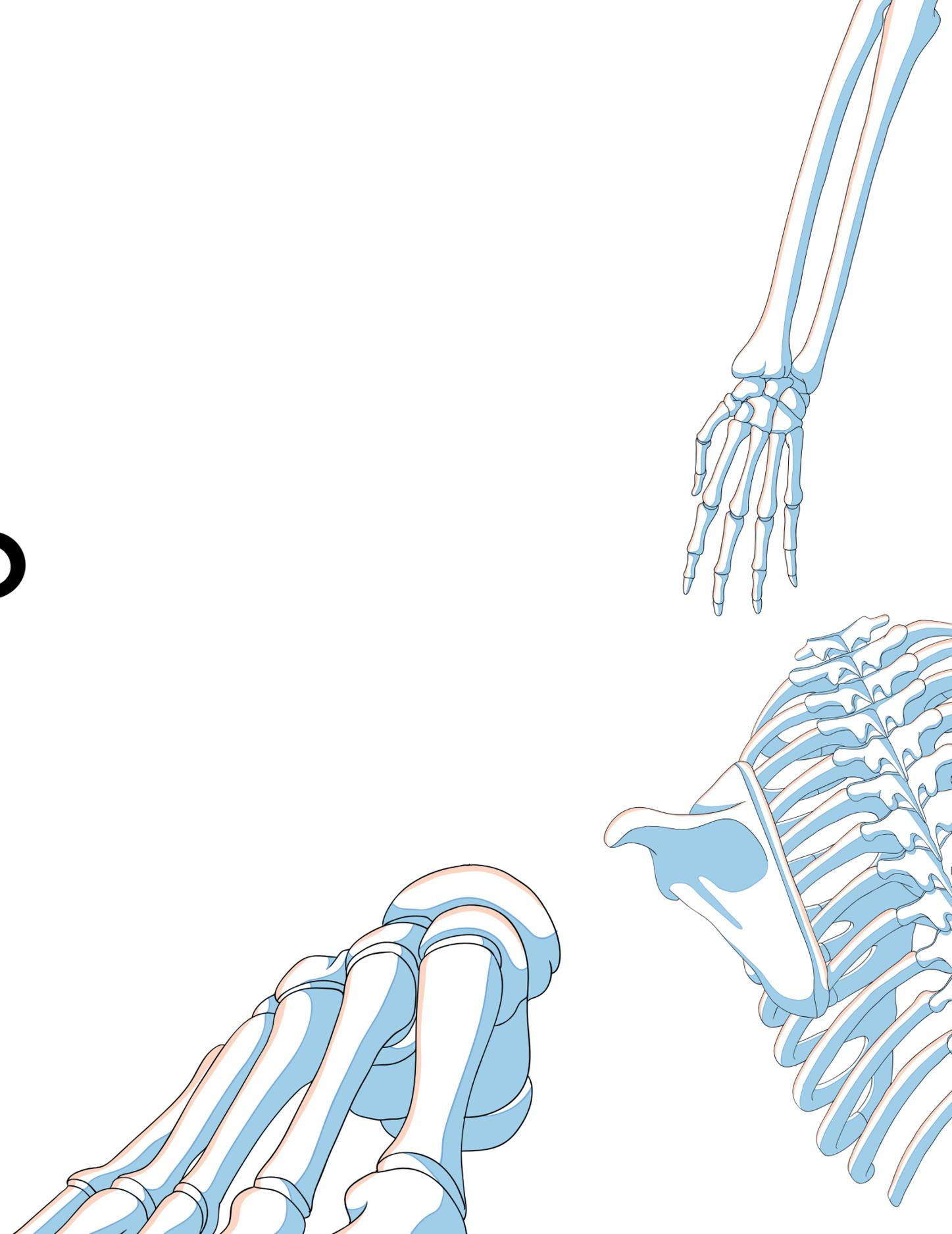

Región Anterior del Cuello

Platisma

Vista anterior del cuello



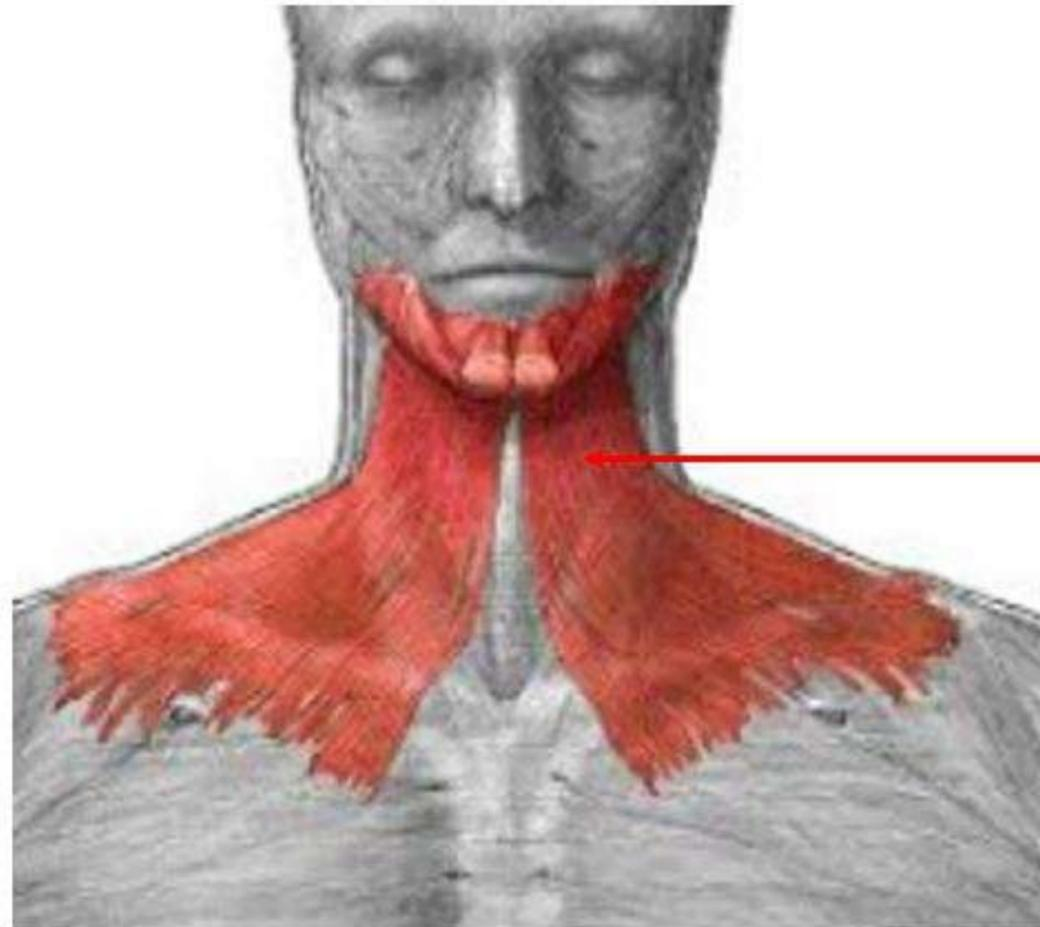

Vista lateral del cuello



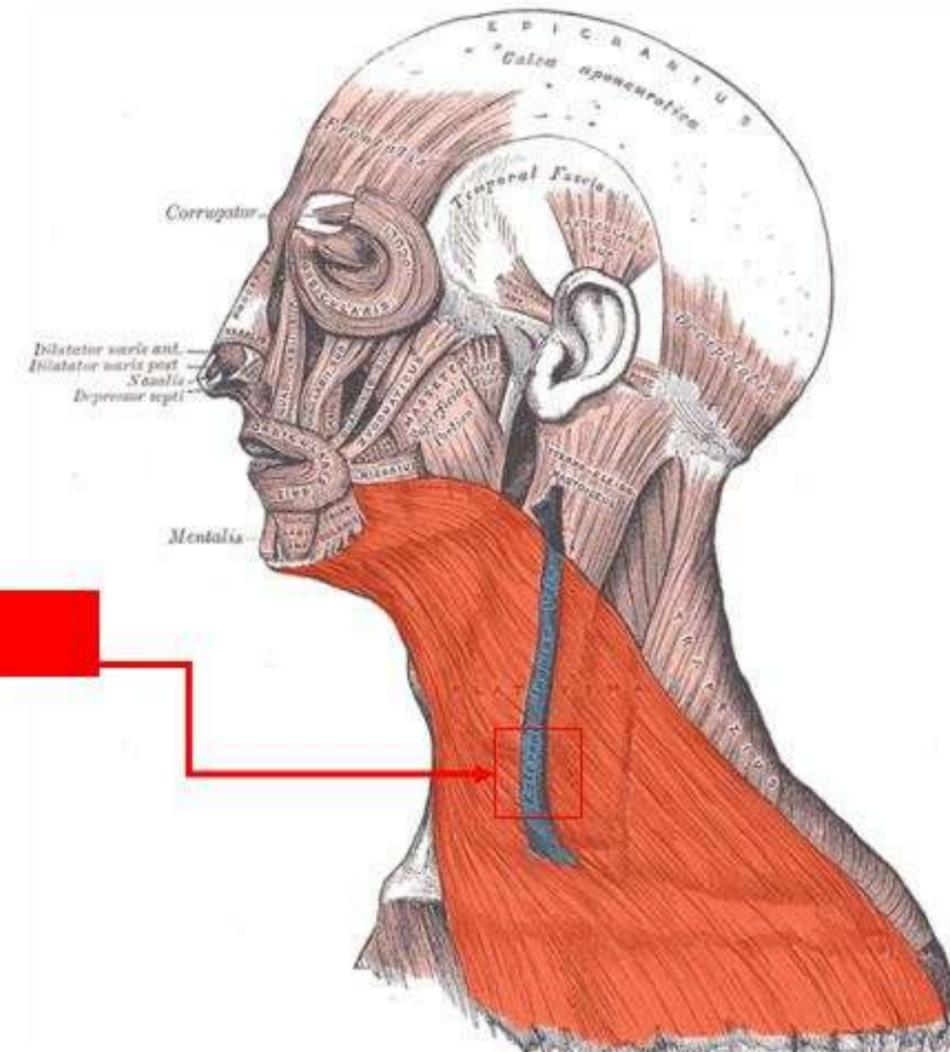

Músculo platisma

Región Lateral del cuello

ESTERNOCLEIDOMASTOIDEO



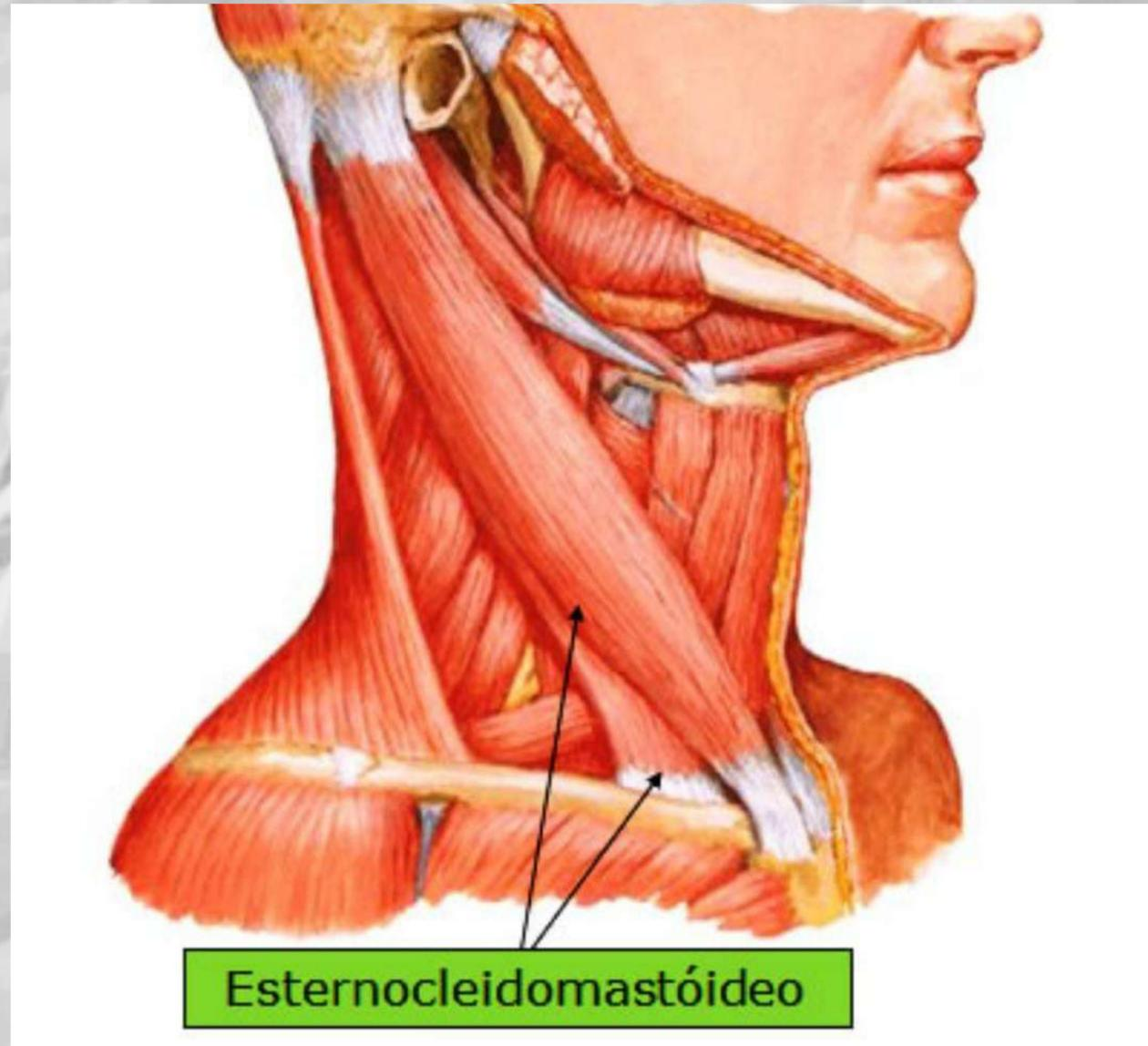

ESCALENO ANTERIOR



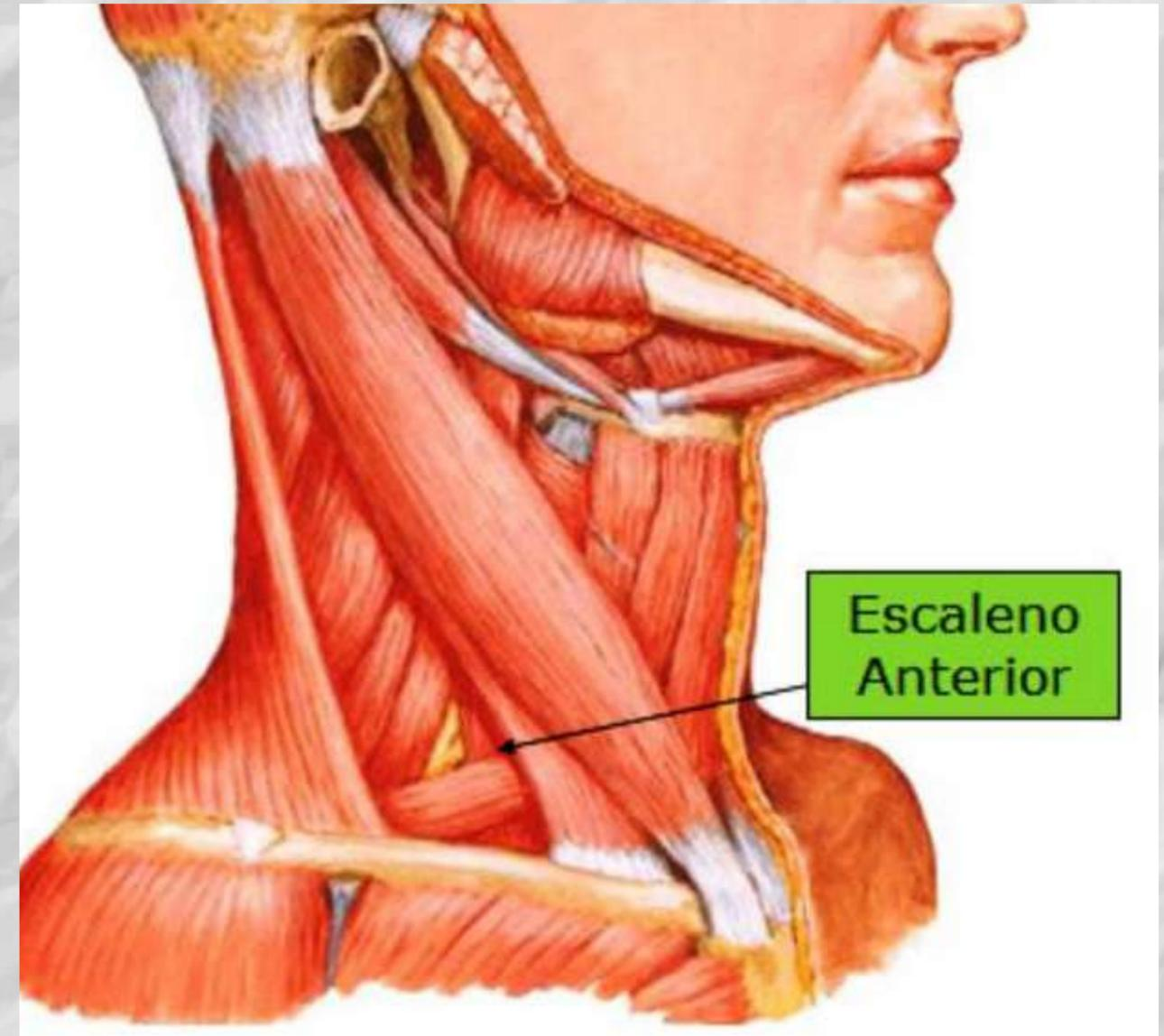

Escaleno Medio

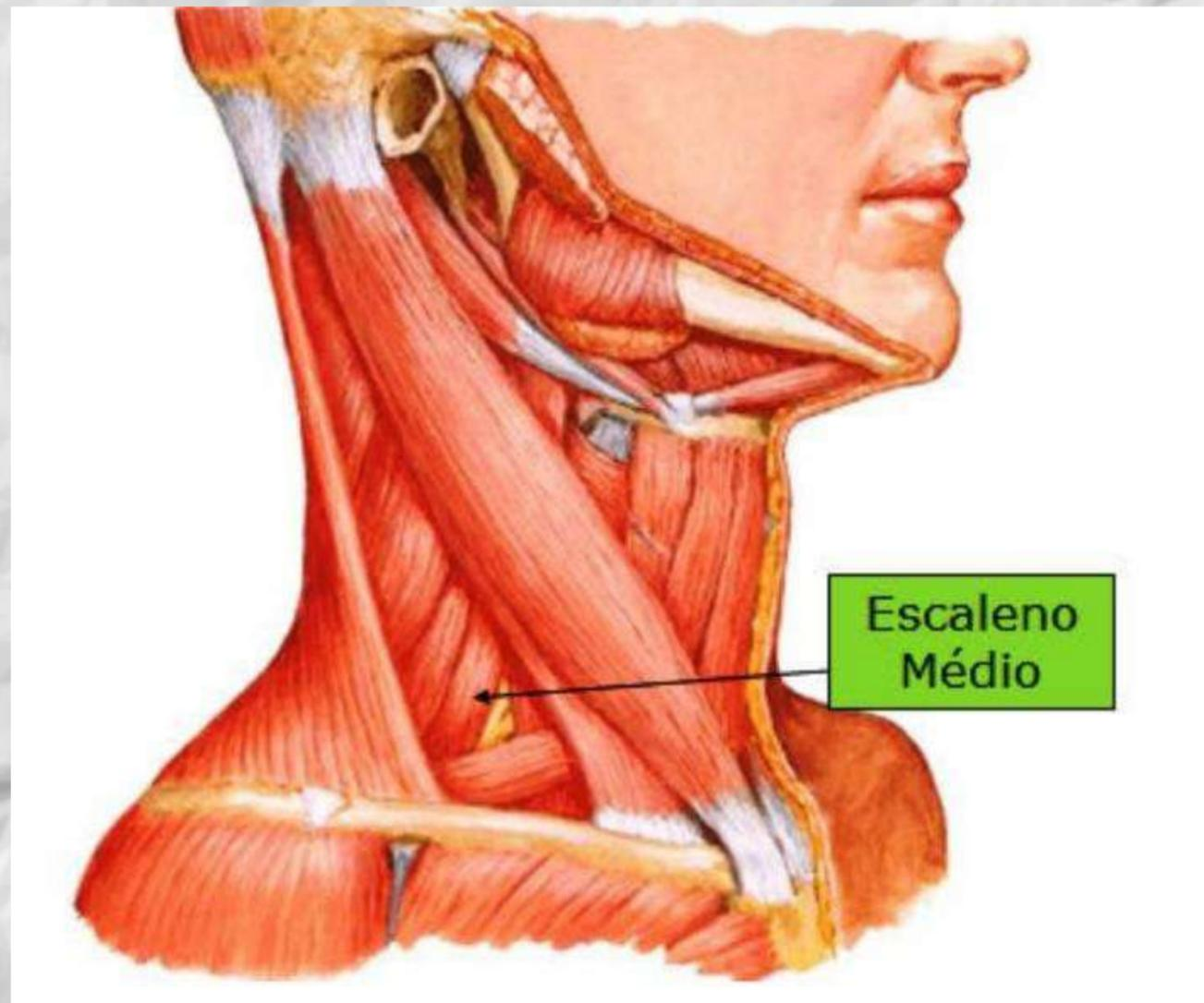

Escaleno posterior

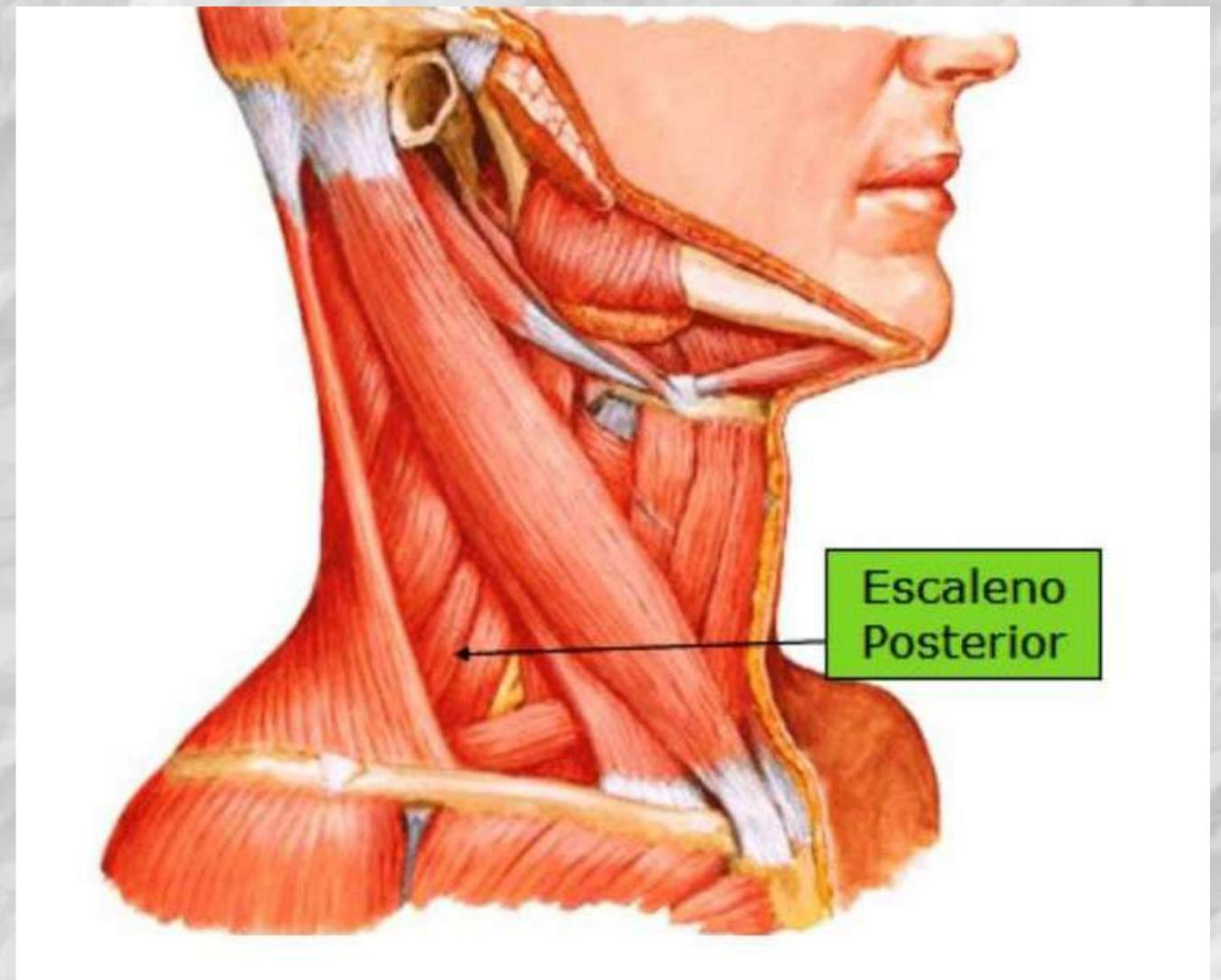

LADO DEL RECTO DE LA CABEZA

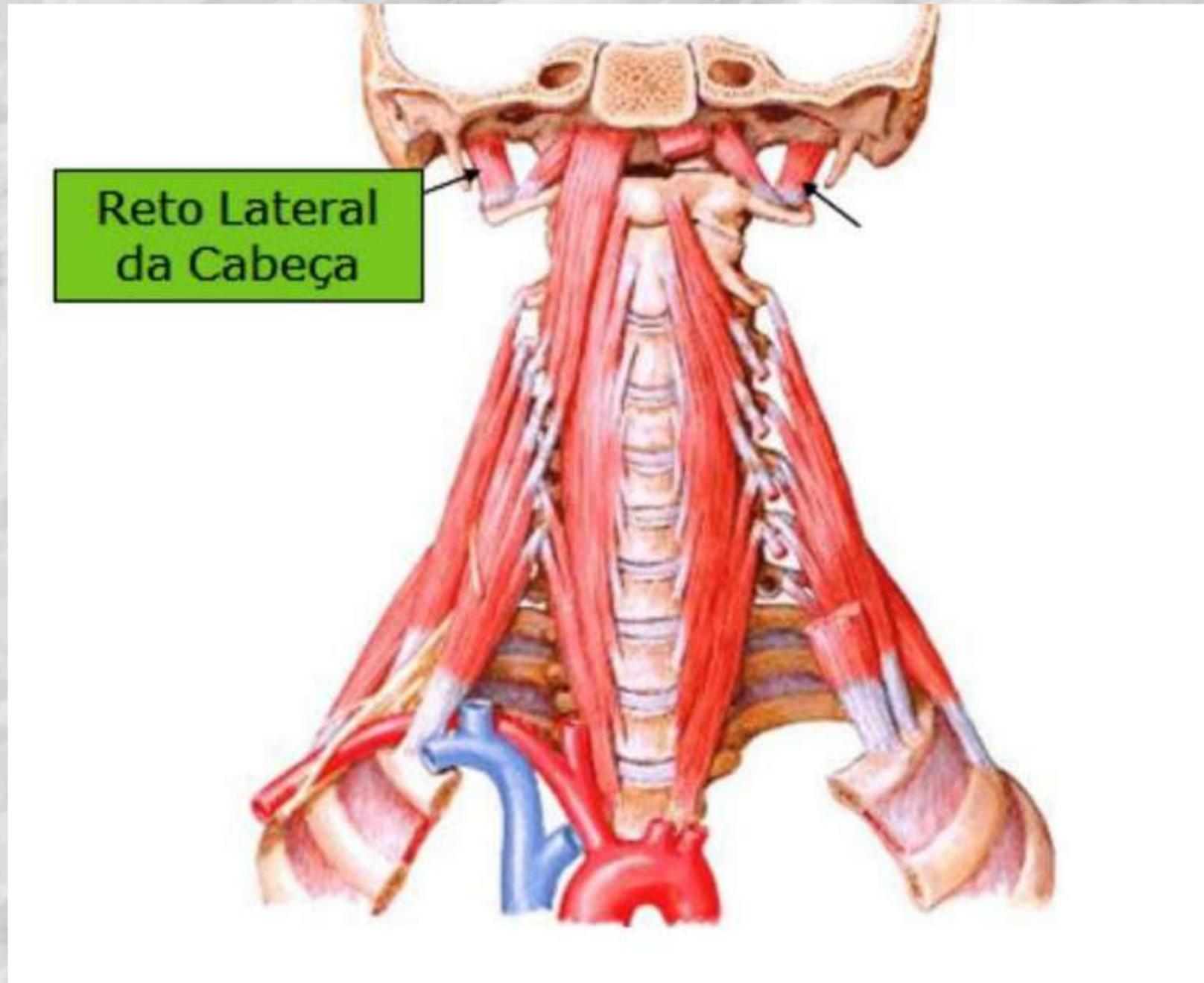

MUSCULOS
SUPRAHIOIDEOS



Digástrico



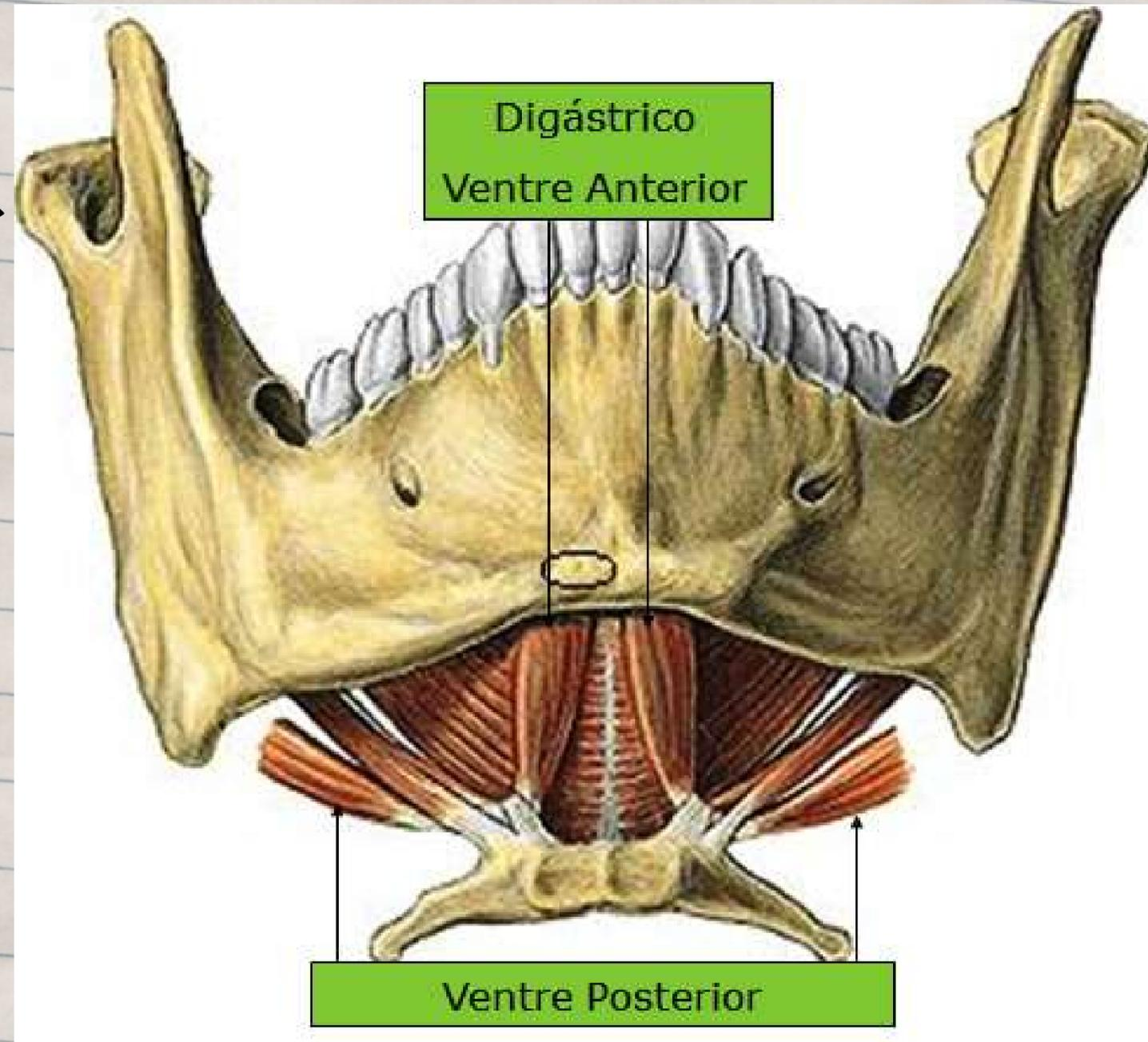

Estiloideo



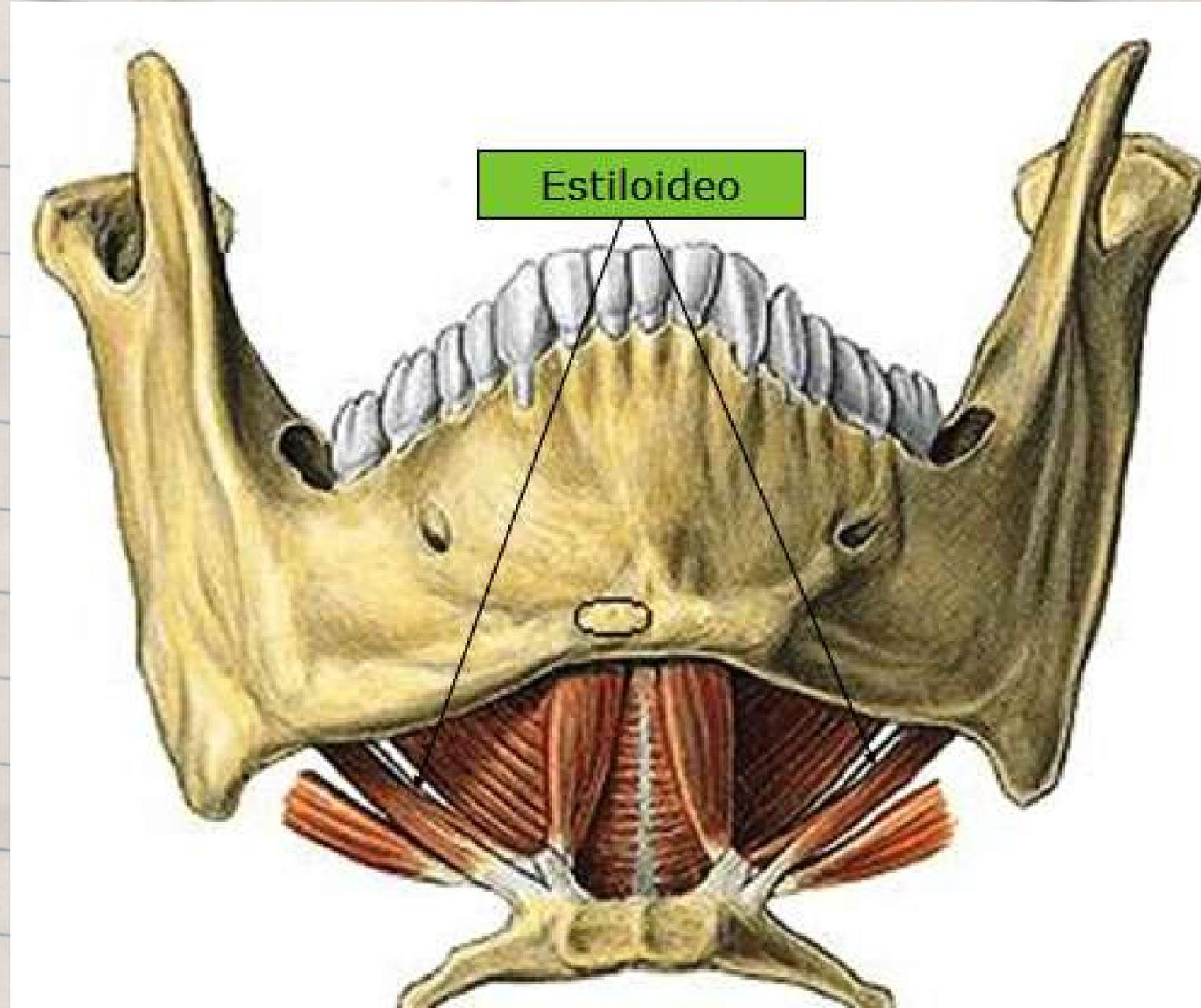

Miloiódo

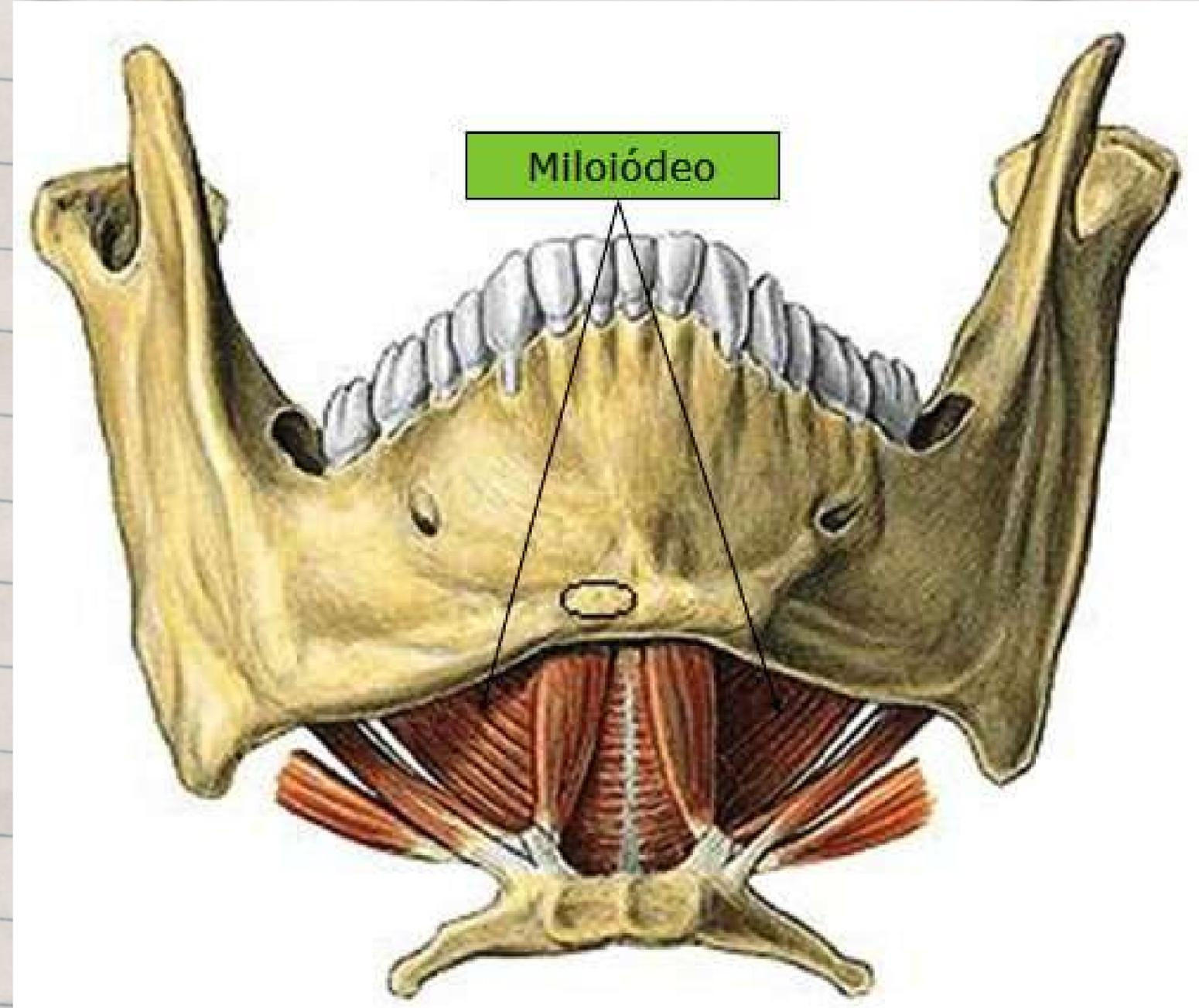

Genioide



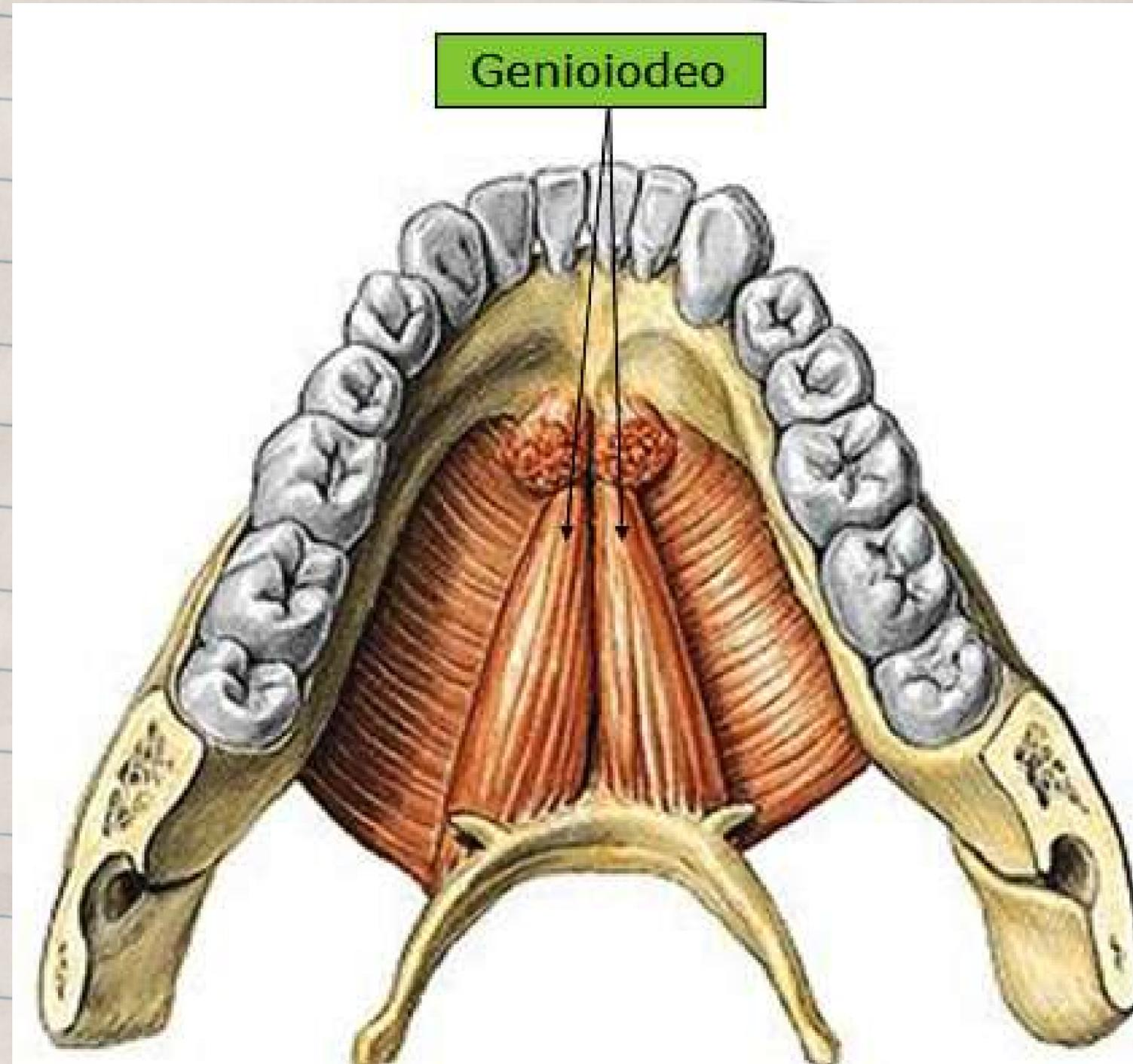

Músculos Supra-Hioideos

  Auladeanatomia.com

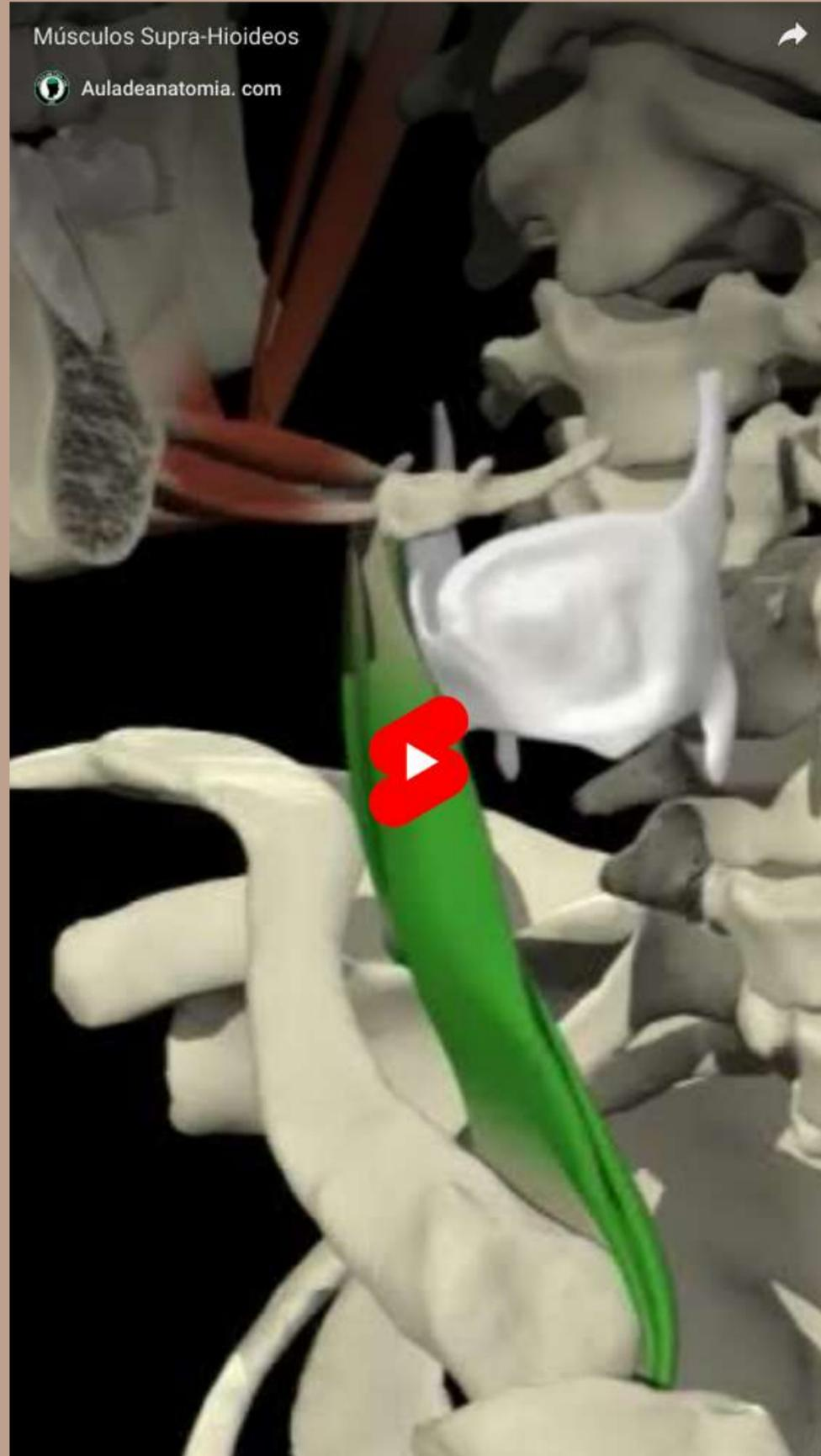

REGIÓN PREVERTEBRAL

Largo de la cabeza



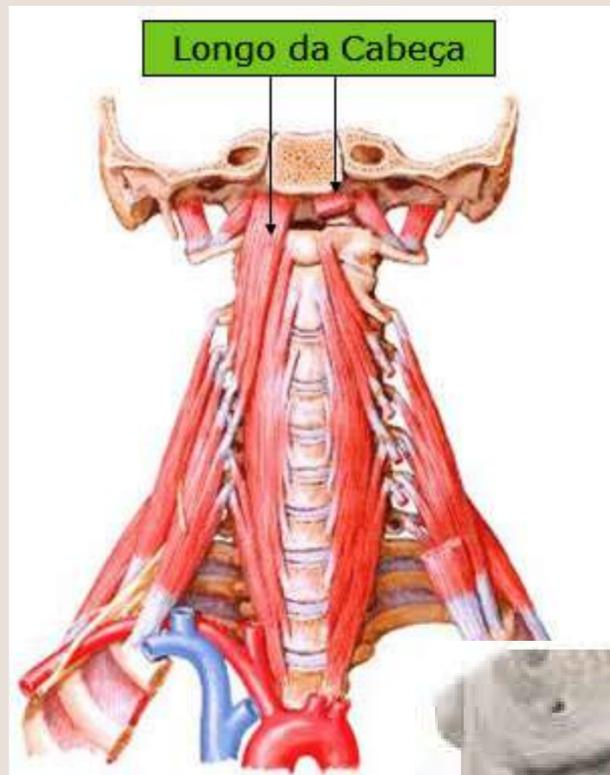

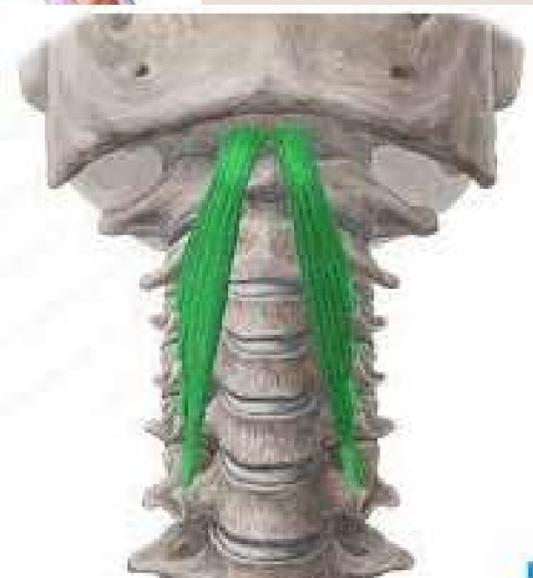

Recto anterior mayor de la cabeza

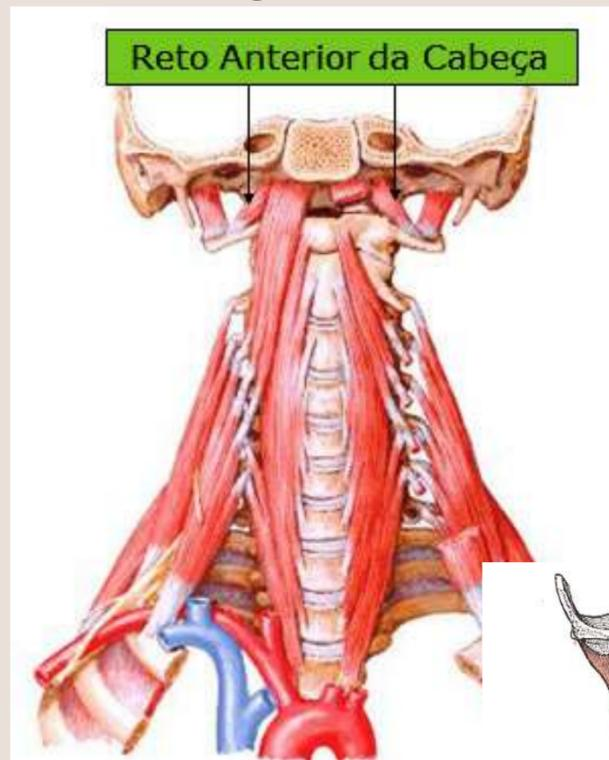

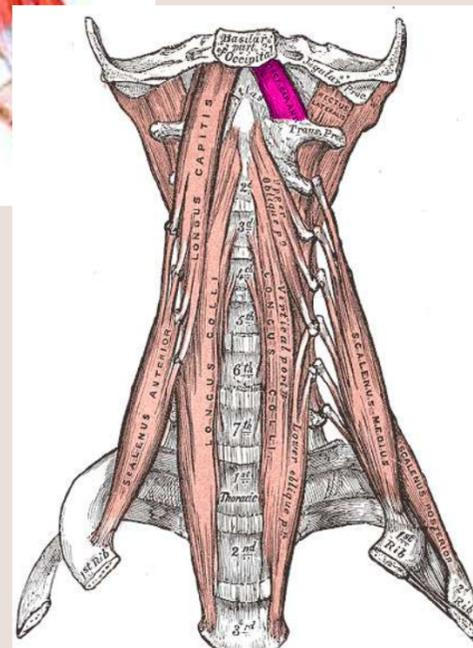

Largo de cuello

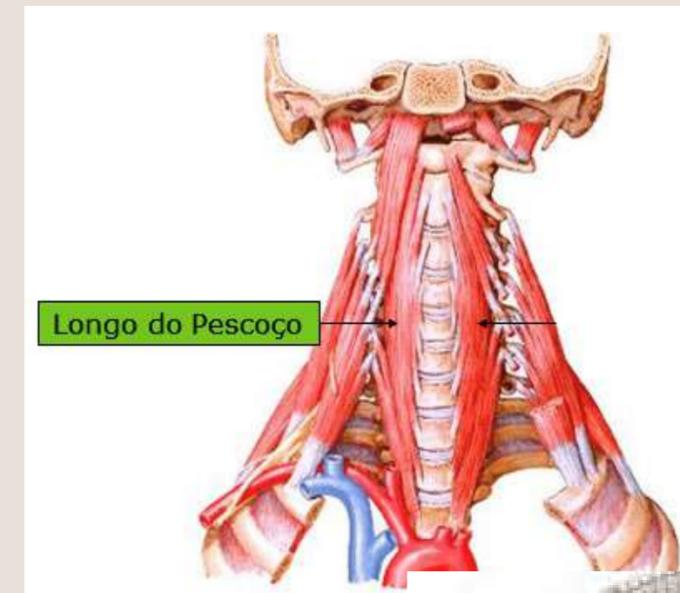

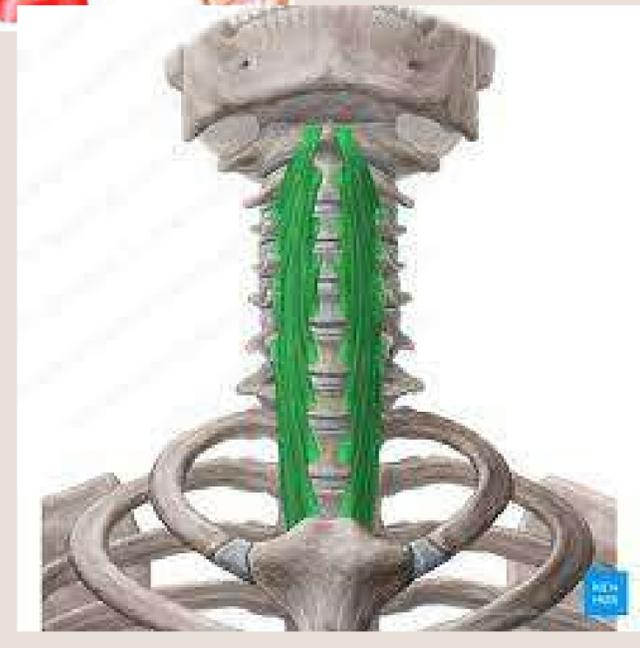

Músculos infrahioideos

esternohioideo



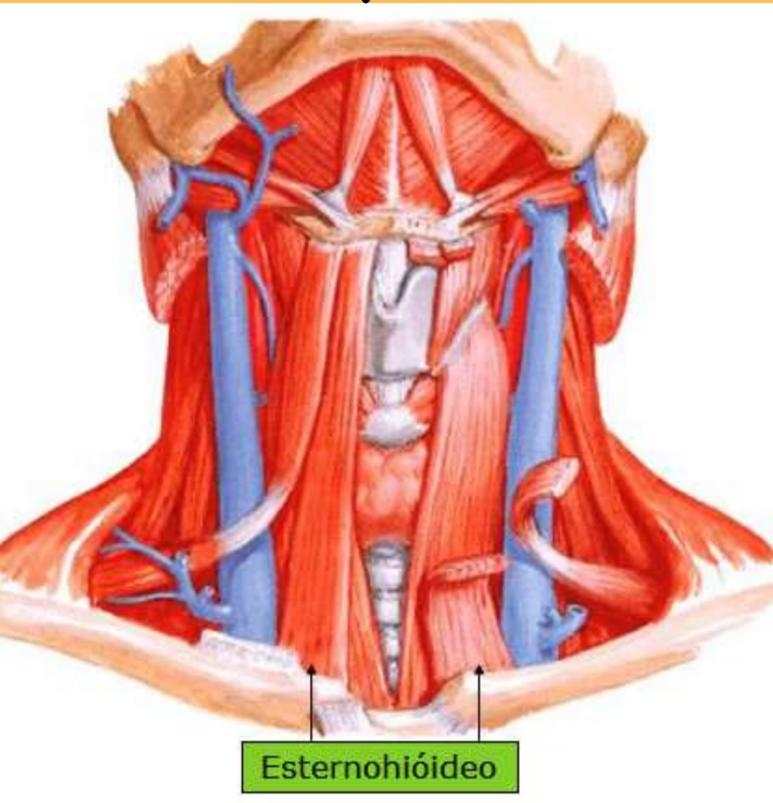

esternotiroideo



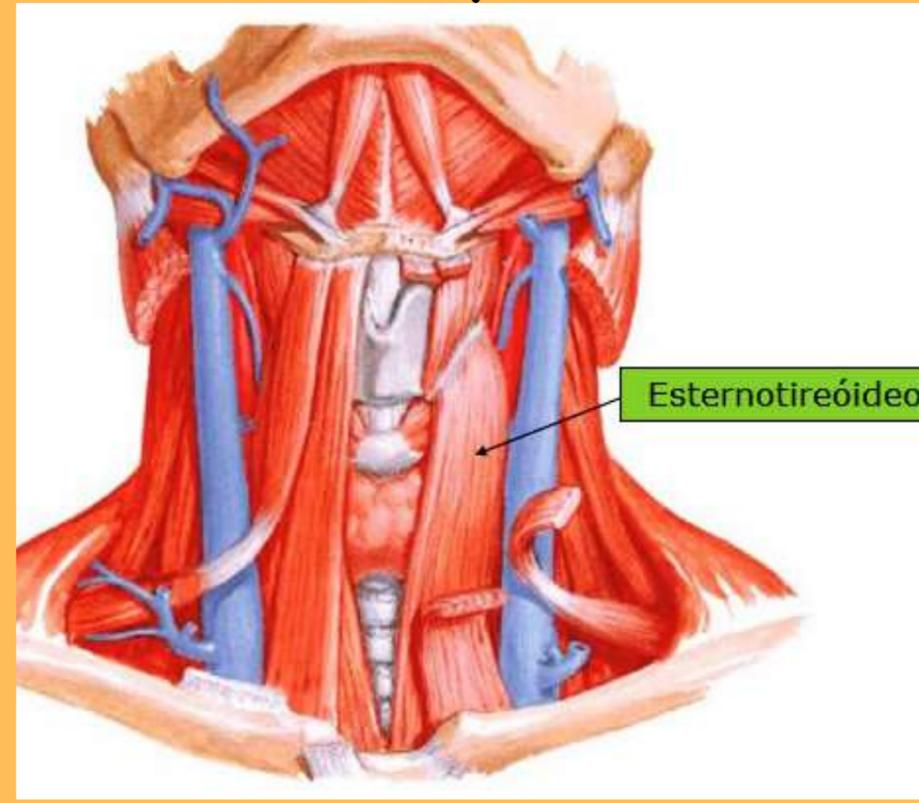

Tiroides



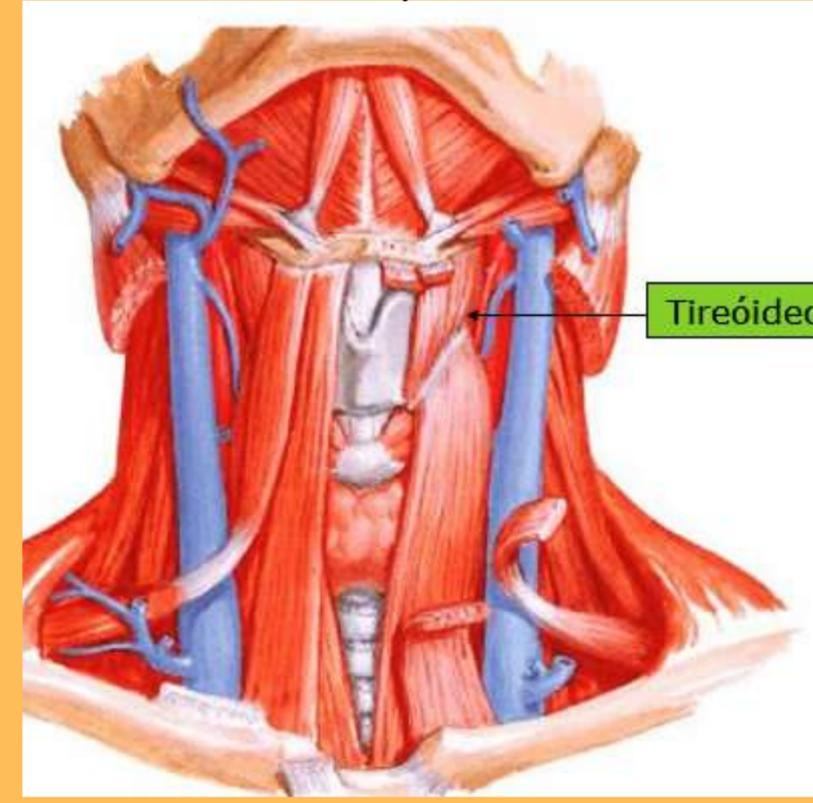

omohioideo

